Thoracic Medicine

Volume 37 • Number 4 • December 2022

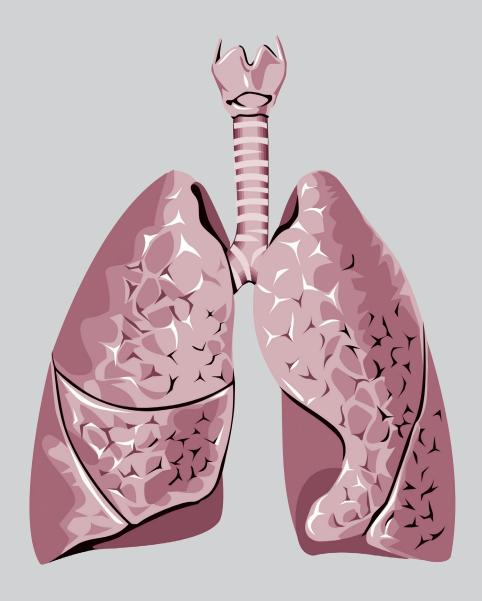

The Official Journal of



Taiwan Society of Pulmonary and Critical Care Medicine





Taiwan Society of Sleep Medicine



Taiwan Society of Tuberculosis and Lung Diseases

Thoracic Medicine

The Official Journal of Taiwan Society of Pulmonary and Critical Care Medicine Taiwan Society for Respiratory Therapy Taiwan Society of Sleep Medicine Taiwan Society of Tuberculosis and Lung Diseases

Publisher

Hao-Chien Wang, M.D., Ph.D., President

Taiwan Society of Pulmonary and Critical Care Medicine

Chia-Chen Chu, Ph.D., RRT, FAARC President

Taiwan Society for Respiratory Therapy

Yi-Wen Huang, M.D., President

Taiwan Society of Tuberculosis and Lung Diseases

Hsueh-Yu Li, M.D., President

Taiwan Society of Sleep Medicine

Editor-in-Chief

Kang-Yun Lee, M.D., Ph.D., Professor

Taipei Medical University-Shuang Ho Hospital, Taiwan

Deputy Editors-in- Chief

Shang-Gin Wu, M.D., Ph.D.

National Taiwan University Hospital, Taiwan

Editorial Board

Section of Pulmonary and Critical Care Medicine

Jin-Yuan Shih, M.D., Professor National Taiwan University Hospital, Taiwan

Gee-Chen Chang, M.D., Professor

Chung Shan Medical University Hospital, Taiwan

Chung-Chi Huang, M.D., Professor

Linkou Chang Gung Memorial Hospital, Taiwan

Kuang-Yao Yang, M.D., Ph.D., Professor

Taipei Veterans General Hospital, Taiwan

Chi-Li Chung, M.D., Ph.D., Associate Professor

Taipei Medical University Hospital, Taiwan

Section of Respiratory Therapy

Hue-Ling Lin, Ph.D. RRT, RN, FAARC, Associate Professor Chang Gung University. Taiwan

I- Chun Chuang, Ph.D., Assistant Professor

Kaohsiung Medical University College of Medicine, Taiwan Jia-Jhen Lu, Ph.D.,

Professor

Fu Jen Catholic University,

Taiwan Shih-Hsing Yang, Ph.D.,

Associate Professor Fu Jen Catholic University, Taiwan

Chin-Jung Liu, Ph.D., Associate Professor

China Medical University, Taiwan

Section of Tuberculosis and Lung Diseases

Jann-Yuan Wang, M.D., Professor

National Taiwan University Hospital, Taiwan

Chen-Yuan Chiang, M.D., Associate Professor

Taipei Municipal Wanfang Hospital, Taiwan

Ming-Chi Yu, M.D., Professor Taipei Municipal Wanfang Hospital. Taiwan

Yi-Wen Huang, M.D., Professor

Changhua Hospital, Ministry of Health & Welfare, Taiwan

Wei-Juin Su, M.D., Professor Taipei Veterans General Hospital. Taiwan

Section of Sleep Medicine

Li- Ang Lee, M.D., Associate Professor

Linkou Chang Gung Memorial Hospital, Taiwan

Pei-Lin Lee, M.D., Assistant Professor

National Taiwan University Hospital. Taiwan

Hsin-Chien Lee, M.D., Associate Professor

Taipei Medical University-Shuang-Ho Hospital, Taiwan

Kun-Ta Chou, M.D., Associate Professor

Taipei Veterans General Hospital, Taiwan

Li-Pang Chuang, M.D., Assistant Professor

Linkou Chang Gung Memorial Hospital. Taiwan

International Editorial Board

Charles L. Daley, M.D., Professor

National Jewish Health Center, Colorado, USA

Chi-Chiu Leung, MBBS, FFPH, FCCP, Professor

Stanley Ho Centre for Emerging Infectious Diseases, Hong Kong, China

Daniel D. Rowley, MSc, RRT-ACCS, RRT-NPS, RPFT, FAARC

University of Virginia Medical Center, Charlottesville, Virginia, U.S.A.

Fang Han, M.D., Professor

Peking University People's Hospital Beijing, China

Huiqing Ge, Ph.D.

Sir Run Run Shaw Hospital, School of Medicine, Zhejiang University Hangzhou, China

J. Brady Scott, Ph.D., RRT-ACCS, AE-C, FAARC, FCCP,

Associate Professor

Rush University, Chicago, Illinois. USA

Kazuhiro Ito, Ph.D., DVM, Honorary Professor

Imperial College London, UK

Kazuo Chin (HWA BOO JIN), M.D., Professor

Graduate School of Medicine, Kyoto University

Masaki Nakane, M.D., Ph.D., Professor

Yamagata University Hospital,

Japan Naricha Chirakalwasan, M.D.,

FAASM, FAPSR, Associate Professor

Faculty of Medicine, Chulalongkorn University, Thailand

Petros C. Karakousis, M.D., Professor

The Johns Hopkins University School of Medicine, USA

Thoracic Medicine

The Official Journal of

Taiwan Society of Pulmonary and Critical Care Medicine

Taiwan Society for Respiratory Therapy

Taiwan Society of Sleep Medicine

Taiwan Society of Tuberculosis and Lung Diseases

Volume



Number

December 2022

CONTENTS

Suey-Haur Lee, Wen-Feng Fang

Orginial Articles	
Clinical Weaning Factors for Prolonged Mechanical Ventilation Patients: A Retrospective Study in Central Taiwan	256~265
Tao-An Chen, Chang-Sheng Lin, Chung-Yu Huang, Szu-Chi Pai, Ya-Ting Chuang, Chieh-Hui Lin	
Bradycardia in Patients with COVID-19 Jou-Chun Wu, Chao-Hsien Chen, Yen-Hsiang Tang, Hsin-Pei Chung, Yen-Ting Chen, Kuan-Chih Kuo, Wen-Kuei Chang, Chang-Yi Lin, Chieh-Jen Wang	266~276
Case Reports	
Congenital Bronchial Atresia – A Case Report Guo-Zhi Wang, Frank Cheau-Feng Lin	277~281
Intralobar Pulmonary Sequestration with a Significantly Elevated CA 19-9 Level: A Case Report	282~287
Kuan-Ming Su, Hsao-Hsun Hsu, Hao-Chien Wang	
ROS1-mutated NSCLC with an Uncommon Fusion Partner Treated with Crizotinib – From an Initial Good Response to Acquired Resistance and Rapid Progression	288~294
Drainless Uniportal Thoracoscopic Pneumonectomy for Carcinoid Tumors – A Case Report Tzu-Ning Kao, Mong-Wei Lin, Jin-Shing Chen	295~300
Mediastinal Schwannoma Diagnosed by Endobronchial Ultrasound Transbronchial Need Aspiration (EBUS-TBNA) – A Case Report Yueh-Lin Lee, Chieh-Mo Lin, Chun-Hsien Lin, Jing-Lan Liu, Yu-Ching Lin, Meng-Jer Hsieh	
Stridor in a 24-year-old Male Treated With Bronchoscopic Electrocautery: A Case Report	306~312
Hsuan Feng Wu, Yi-Hsi Wang, Wen-Feng Fang Endometrial Metastasis of Lung Adenocarcinoma Mimicking Uterine Leiomyoma: A Case Report and Literature Review	313~320
Chieh-Yung Wang, Nien-Tzu Liu, Li-Fan Lin, Chen-Liang Tsai, Chung-Kan Peng, Chi-Hao Shen	
Pulmonary Cavitation Lesions from Metastasized Urothelial Carcinoma Mimicking Prima Lung Cancer: A Case Report	-
Kai-Chao Chang, Chun-Chieh Wu, Mei-Hsuan Lee, Jen-Ye Hung Refractory Hypoxemia Caused by a Bronchoesophageal Fistula: A Case Report and Literature Review	325~331
Hao-Chung Tsai, Chieh-Yung Wang, Chen-Liang Tsai	
Successful Treatment of latrogenic Tracheal Injury with Stent Placement and Extracorporeal Membrane Oxygenation – A Case Report Hsien-Chi Liao, Jen-Hao Chuang, Wei-Ling Hsiao, Ke-Cheng Chen	332~338
Conservative Management of Tracheal Laceration after Blunt Chest Trauma: A Case Report Yen-Lin Wu, Hwai-Luh Chang, Yei-San Hsieh	339~343
Dilemma of Difficult Airway Management in a Patient with COVID-19: Case Report and Literature Review	344~350

Clinical Weaning Factors for Prolonged Mechanical Ventilation Patients: A Retrospective Study in Central Taiwan

Tao-An Chen¹, Chang-Sheng Lin^{2,3}, Chung-Yu Huang⁴, Szu-Chi Pai¹, Ya-Ting Chuang⁵, Chieh-Hui Lin²

Introduction: Mechanical ventilation is the most commonly used short-term life support technique in the world. But, about 5-10% of mechanical ventilation patients will progress from acute to chronic critical illness and require prolonged mechanical ventilation (PMV). Only 50% of these PMV patients are successfully liberated from mechanical ventilation. Therefore, improving the successful weaning rate and determining the influencing factors are important issues. This study aimed to analyze the factors for successful weaning of respiratory care center (RCC) patients and to determine the important weaning factors in PMV patients.

Methods: This was a single-center, retrospective study with 65 patients. This study collected and analyzed patients over the age of 20 in the RCC from October 2019 to August 2020.

Results: We found that patients who were successfully weaned from the ventilator had higher Glasgow Coma Scale (GCS) scores, and higher free thyroid (free T4), albumin and calcium levels on admission. In addition, they had lower APACHE II scores, C-reactive protein (CRP), and aspartate aminotransferase on admission. The patients also had higher systolic blood pressure before extubation, higher arterial carbon dioxide partial pressure (PaCO₂) after extubation, and high average albumin and average prealbumin values at the RCC.

Conclusion: We found that APACHE II scores, GCS scores, albumin, calcium, CRP, free T4, GOT are important weaning factors for patients admitted to the RCC. Systolic blood pressure and PaCO₂ are important influencing factors before and after the patient is released from the ventilator. In addition to this, average albumin and prealbumin are important weaning maintenance factors when PMV patients are in the RCC. (*Thorac Med 2022; 37: 256-265*)

Key words: Prolonged mechanical ventilation, weaning, respiratory care center

¹Division of Respiratory Therapy, Department of Chest Medicine, Show Chwan Memorial Hospital, Changhua, Taiwan, ²Department of Chest Medicine, Show Chwan Memorial Hospital, Changhua, Taiwan, ³Department of Nursing, Hung Kuang University, Taichung, Taiwan, ⁴Department of Nephrology, Show Chwan Memorial Hospital, Changhua, Taiwan, ⁵Surgical Intensive Care Unit, Show Chwan Memorial Hospital, Changhua, Taiwan Address reprint requests to: Dr. Chieh-Hui Lin, No. 542, Sec. 1, Zhongshan Rd., Changhua City, Changhua County 500009, Taiwan (R.O.C.)

Bradycardia in Patients with COVID-19

Jou-Chun Wu¹, Chao-Hsien Chen^{1,2}, Yen-Hsiang Tang^{2,3}, Hsin-Pei Chung^{1,2}, Yen-Ting Chen^{1,2}, Kuan-Chih Kuo^{1,2}, Wen-Kuei Chang^{1,2}, Chang-Yi Lin^{1,2}, Chieh-Jen Wang^{1,2}

Introduction: Previous studies have reported that COVID-19 infection-related bradycardia is a predictor of a poor prognosis. Remdesivir and tocilizumab were also reported as risk factors for bradycardia. In this study, we aimed to investigate the occurrence of bradycardia among COVID-19 patients and its potential relationship with mortality.

Methods: Adult patients admitted to MacKay Memorial Hospital with COVID-19 infection from May to June 2021 were enrolled for analysis. Patients using medication for rate control, or who developed end-of-life bradycardia, were excluded. Bradycardia was defined as a persistent heart rate of fewer than 60 bpm on 2 separate occasions with a minimum 4-hour gap during hospitalization.

Results: A total of 259 patients were included, and 75 (29%) experienced bradycardia during their hospitalization. Patients in the bradycardia group had a lower lymphocyte count, higher neutrophil/lymphocyte ratio, and increased GOT, GPT, LDH, ferritin, and CRP. Bradycardia was also related to more frequent use of systemic corticosteroids, remdesivir, tocilizumab, and enoxaparin. But after multiple logistic regression, only tocilizumab was recognized as a risk factor for bradycardia (odds ratio [OR]: 2.6512, 95% confidence interval [CI]: 1.3307-5.2823, p=0.0056). There was no significant difference in in-hospital mortality among patients with bradycardia using multivariate logistic regression analysis (OR: 1.0476, 95% CI: 0.3340-3.2857, p=0.9365).

Conclusion: Bradycardia is a frequent phenomenon among hospitalized COVID-19 patients. Patients who had bradycardia events were more likely to receive tocilizumab, but not remdesivir treatment. Bradycardia events were not correlated with mortality in our patient group. Determining the mechanisms of bradycardia among COVID-19 patients requires further study. (*Thorac Med 2022; 37: 266-276*)

Key words: Bradycardia, COVID-19, mortality, remdesivir, tocilizumab

¹Division of Pulmonary Medicine, Department of Internal Medicine, MacKay Memorial Hospital, Taipei City, Taiwan, ²Department of Medicine, MacKay Memorial Collage, New Taipei City, Taiwan, ³Department of Critical Care Medicine, MacKay Memorial Hospital, Taipei City, Taiwan

Address reprint requests to: Dr. Chieh-Jen Wang, MacKay Memorial Hospital, Tamsui Branch, No. 45, Minsheng Rd., Tamsui District

Congenital Bronchial Atresia – A Case Report

Guo-Zhi Wang¹, Frank Cheau-Feng Lin^{1,2}

Congenital bronchial atresia is a rare airway malformation in which a segmental or lobar bronchus is isolated from the main airway, and corresponding lung tissue is hyperinflated via collateral pathways and becomes emphysematous. We reported a young man with congenital bronchial atresia who presented with chronic cough with a borderline restriction of pulmonary function, and was treated successfully with thoracoscopic tri-segmentectomy. Possible differential diagnoses were also discussed. *(Thorac Med 2022; 37: 277-281)*

Key words: congenital bronchial atresia, pulmonary emphysema, airway malformation, adult

¹Division of Thoracic Surgery, Department of Surgery, Chung Shan Medical University Hospital, Taichung, Taiwan, R.O.C, ²College of Medicine, Chung Shan Medical University, Taichung, Taiwan, R.O.C. Address reprint requests to: Dr. Frank Cheau-Feng Lin, No.110, Sec.1, Jianguo N. Rd., Taichung City 40201, Taiwan

Intralobar Pulmonary Sequestration with a Significantly Elevated CA 19-9 Level: A Case Report

Kuan-Ming Su¹, Hsao-Hsun Hsu², Hao-Chien Wang¹

Pulmonary sequestration is a rare congenital malformation of non-functioning lung tissue that does not communicate with the airway system and that receives its blood supply from anomalous systemic arteries. An intralobar pulmonary sequestration often presents as an incidental finding on chest computed tomography or is diagnosed via histopathological review of a resected lung tumor. Some cases may have cough, hemoptysis, dyspnea or recurrent pulmonary infections at a certain segment. Over the past 3 decades, there have been several case reports that describe the association between pulmonary sequestration and elevated CA 19-9, which is a widely used tumor marker for gastrointestinal and pancreatobiliary cancers. The underlying mechanism of the elevated CA 19-9 in pulmonary sequestration was thought to be a chronic inflammatory process of the epithelial cells, or an infection, such as Aspergillus or Mycobacterium. In this case report, we present a 50-year-old woman who had a cough with persistent right lower lung opacity for 3 years. An elevated serum CA 19-9 level, up to 3670 U/ml, which was the highest among reported cases, was found in the patient's health exam 1 year prior to her initial presentation. The patient had no evident malignancies. Intralobar pulmonary sequestration was diagnosed by contrast-enhanced computed tomography, and the patient received a right lower lobectomy. Her CA 19-9 level returned to a normal range 4 months after the operation. (Thorac Med 2022; 37: 282-287)

Key words: Pulmonary sequestration, carbohydrate antigen 19-9 (CA 19-9)

¹Division of Pulmonary and Critical Care Medicine, Department of Internal Medicine, National Taiwan University Hospital and College of Medicine, National Taiwan University, Taipei, Taiwan, ²Division of Thoracic Surgery, Department of Surgery, National Taiwan University Hospital and College of Medicine, National Taiwan University, Taipei, Taiwan

Address reprint requests to: Dr. Hao-Chien Wang, Division of Pulmonary and Critical Care Medicine, Department of Internal Medicine, National Taiwan University Hospital, No. 7, Chung-Shan South Road, Taipei 100, Taiwan

ROS1-mutated NSCLC with an Uncommon Fusion Partner Treated with Crizotinib – From an Initial Good Response to Acquired Resistance and Rapid Progression

Chien-Yu Lin^{1,2}, Chia-Hao Hu¹, Che-Wei Hsu³, Chien-Chung Lin^{1,2}

ROS1+ non-small cell lung cancer (NSCLC) is a heterogeneous disease with at least 24 distinct fusion partners and five fusion partners (CD74, SLC34A2, SDC4, ERZ, and TPM3) primarily made up of the ROS1+ patients with NSCLC. A recent study proposed that ROS1 fusion partners may be classified as CD74-ROS1 and non-CD74-ROS1, since these 2 groups have different responses to crizotinib, and a predilection for central nervous system metastasis. Intergenic-breakpoint fusions are defined as 1 or both genomic breakpoints localizing to the intergenic regions; however, whether these intergenic-breakpoint fusions can be activated or not remains unresolved. Here, we reported a case of advanced ROS1 fusion gene rearrangement lung adenocarcinoma, which initially responded to crizotinib, but then recurred within 3 months. The DNA next-generation sequencing for liquid biopsy showed G2032R and L2026M mutations, and an uncommon ROS1 fusion with an intron (ROS1-LOC100505984 rearrangement); however, the patient did not respond to cabozantinib, and instead experienced disease progression. (*Thorac Med 2022; 37: 288-294*)

Key words: Crizotinib, Cabozantinib, uncommon fusion partner, intergenic-breakpoint fusion, intron

¹Department of Internal Medicine, National Cheng Kung University Hospital, ²Division of Pulmonary Medicine, Department of Internal Medicine, National Cheng Kung University Hospital, ³Department of Pathology, National Cheng Kung University Hospital.

Address reprint requests to: Dr. Chien-Chung Lin, Department of Internal Medicine and Institute of Clinical Medicine, College of Medicine, National Cheng Kung University Hospital, 138 Sheng-Li Road, Tainan 704, Taiwan.

Drainless Uniportal Thoracoscopic Pneumonectomy for Carcinoid Tumors — A Case Report

Tzu-Ning Kao¹, Mong-Wei Lin¹, Jin-Shing Chen¹

Drainless uniportal thoracoscopic pneumonectomy for lung cancer has not been reported. Here, we reported 2 patients with centrally located carcinoid tumors who underwent drainless uniportal thoracoscopic pneumonectomy. A 49-year-old woman and a 38-year-old woman were diagnosed with carcinoid tumor and were treated using minimally invasive uniportal thoracoscopic surgery. The surgery resulted in small wounds, less pain, and fewer infection sites, leading to better postoperative recovery. Without the drainage tube, complications related to tube placement and imbalanced thoracic cavity pressure could be avoided. The successful outcomes of our 2 patients suggest that drainless uniportal thoracoscopic pneumonectomy is safe, technically feasible, and can be used in selected patients. *(Thorac Med 2022; 37: 295-300)*

Key words: carcinoid tumor, minimally invasive surgery, uniportal thoracoscopic pneumonectomy

¹Department of Surgery, National Taiwan University Hospital and National Taiwan University College of Medicine, Taipei, Taiwan.

Address reprint requests to: Dr. Mong-Wei Lin, Department of Surgery, National Taiwan University Hospital and National Taiwan University College of Medicine, No. 7, Chung-Shan South Road, Taipei 10002, Taiwan.

Mediastinal Schwannoma Diagnosed by Endobronchial Ultrasound Transbronchial Needle Aspiration (EBUS-TBNA) – A Case Report

Yueh-Lin Lee¹, Chieh-Mo Lin¹, Chun-Hsien Lin¹, Jing-Lan Liu¹, Yu-Ching Lin¹, Meng-Jer Hsieh^{2,3}

Schwannoma is a peripheral nerve sheath tumor. Schwannomas arising from mediastinal lymph nodes are extremely rare. We reported a 62-year-old male patient who was referred to our chest department due to a 2.7-cm mediastinal nodule that was incidentally found using low-dose computed tomography. Bronchoscopic endobronchial ultrasound (EBUS) revealed a hypoechoic and well-defined tumor surrounded by a hyperechoic capsule. A definite diagnosis of schwannoma was made later based on a specimen obtained by EBUS-guided transbronchial needle aspiration. (*Thorac Med 2022; 37: 301-305*)

Key words: mediastinal schwannoma, endobronchial ultrasound-guided transbronchial needle aspiration (EBUS-TBNA), elastography

¹Division of Pulmonary and Critical Care Medicine, Chang Gung Memorial Hospital, Chiayi Branch, Chiayi, Taiwan, ²Division of Pulmonary and Critical Care Medicine, Chang Gung Memorial Hospital, Linkou, Taoyuan, Taiwan, ³ Department of Respiratory Therapy, School of Medicine, Chang-Gung University, Taoyuan, Taiwan. Address reprint requests to: Dr. Meng-Jer Hsieh, Department of Pulmonary and Critical Care Medicine, Linkou Chang-Gung Memorial Hospital, Chang-Gung Medical Foundation. No.5, Fu-Xin St. Guishan District, Taoyuan City, 333, Taiwan.

Stridor in a 24-year-old Male Treated with Bronchoscopic Electrocautery: A Case Report

Hsuan Feng Wu¹, Yi-Hsi Wang¹, Wen-Feng Fang¹

Stridor is an important sign suggestive of central airway stenosis warranting emergency treatment. We present the case of a 24-year-old male with acute stridor, who was diagnosed with severe upper airway obstruction based on his past acute respiratory failure history, physical examination, spirometry, radiographic imaging, and bronchoscopy. A critical subglottic upper airway obstruction was identified via bronchoscopy. Bronchoscopic electrocautery was performed in the intensive care unit. The patient tolerated this alternative treatment method, rather than undergoing surgical treatment, and had a good outcome. (Thorac Med 2022; 37: 306-312)

Key words: stridor, post-intubation tracheal stenosis, bronchoscopy, electrocautery

¹Division of Pulmonary and Critical Care Medicine, Department of Internal Medicine, Kaohsiung Chang Gung Memorial Hospital, Kaohsiung, Taiwan.

Address reprint requests to: Dr. Wen-Feng Fang, Division of Pulmonary and Critical Care Medicine, Department of Internal Medicine, Kaohsiung Chang Gung Memorial HospitalNo.123, Dapi Rd. Niaosong Dist, Kaohsiung City 83301 Taiwan, R.O.C.

Endometrial Metastasis of Lung Adenocarcinoma Mimicking Uterine Leiomyoma: A Case Report and Literature Review

Chieh-Yung Wang¹, Nien-Tzu Liu², Li-Fan Lin³, Chen-Liang Tsai¹, Chung-Kan Peng¹, Chi-Hao Shen¹

The female genitourinary tract is a rare site of distant metastasis from the lung-- most cases of distant metastases have originated from breast cancer. Here, we report an extremely rare case of metastatic endometrial cancer of lung origin, and present an extensive literature review. A 67-year-old woman with a history of uterine leiomyoma was diagnosed with adenocarcinoma of the right upper lung with left adrenal gland and visceral pleura metastases (stage T2aN0M1c). The positron emission tomography/computed tomography image during staging disclosed an abnormal uptake in the uterine region that was initially considered to be a leiomyoma. Intermittent vaginal bleeding occurred during systemic chemotherapy. Curettage of the uterus was performed, with samples demonstrating adenocarcinoma with metastasis from her known primary lung adenocarcinoma. Local radiation therapy to the endometrial metastasis was arranged; however, the disease progressed, and she died from aspiration pneumonia 11 months after the initial diagnosis of lung cancer. In conclusion, despite its rarity, the occurrence of endometrial metastasis is still possible for patients with lung cancer. The incidental accumulation of fluorodeoxyglucose in the uterus or the presence of postmenopausal vaginal bleeding must be considered malignancy until proven otherwise. (Thorac Med 2022; 37: 313-320)

Key words: endometrial metastasis, lung adenocarcinoma, vaginal bleeding

¹Division of Pulmonary and Critical Care Medicine, Department of Internal Medicine, Tri-Service General Hospital, National Defense Medical Center, Taipei, Taiwan, 2 Department of Pathology, Tri-Service General Hospital, National Defense Medical Center, Taipei, Taiwan, 3 Department of Nuclear Medicine, Tri-Service General Hospital, National Defense Medical Center, Taipei, Taiwan.

Address reprint requests to: Dr. Chi-Hao Shen, Division of Pulmonary and Critical Care Medicine, Department of Internal Medicine, Tri-Service General Hospital, National Defense Medical Center, Taipei, Taiwan, No.325, Sec.2, Chenggong Rd., Neihu District, Taipei City, 11490, Taiwan (R.O.C)

Pulmonary Cavitation Lesions from Metastasized Urothelial Carcinoma Mimicking Primary Lung Cancer: A Case Report

Kai-Chao Chang^{1,3}, Chun-Chieh Wu², Mei-Hsuan Lee^{1,3}, Jen-Ye Hung^{1,3}

The differential diagnosis of pulmonary cavitary lesions is important for clinicians because various critical diseases can present this radiological finding, including cancer, autoimmune diseases, vascular diseases, infections/inflammation, trauma, and congenital diseases. Cancer-related pulmonary cavitary lesions can be caused by primary lung cancer or metastasized malignancies. However, pulmonary cavitary lesions are rarely caused by metastasized urothelial carcinoma. Here, we reported a case of pulmonary cavitation caused by metastasized urothelial carcinoma. (Thorac Med 2022; 37: 321-324)

Key words: Lung cavitary lesions, urothelial carcinoma

¹Division of Pulmonary and Critical Care Medicine, Department of Internal Medicine, Kaohsiung Medical University Hospital; ²Department of Pathology, Kaohsiung Medical University; Hospital, Kaohsiung Medical University; ³Department of Internal Medicine, School of Medicine, College of Medicine Kaohsiung Medical University, Kaohsiung, Taiwan.

Address reprint requests to: Dr. Jen-Ye Hung, Division of Pulmonary and Critical Care Medicine, Department of Internal Medicine, Kaohsiung Medical University Hospital, No.100, Tzyou 1st Rd., Sanmin Dist., Kaohsiung City 80756, Taiwan (R.O.C.)

Refractory Hypoxemia Caused by a Bronchoesophageal Fistula: A Case Report and Literature Review

Hao-Chung Tsai¹, Chieh-Yung Wang¹, Chen-Liang Tsai¹

A 66-year-old man who smoked heavily initially presented with dysphagia, a huge mediastinum, and a lung mass. Adenosquamous lung cancer stage IIIC (AJCC 8th) was diagnosed, and definitive concurrent chemoradiotherapy (CCRT) was initiated when he was in partial remission. Dysphagia occurred during and after CCRT. Panendoscopy revealed radiation esophagitis. One month later, he developed pneumonia and hypoxemic and hypercapnic respiratory failure. Since the hypoxemia persisted, we performed bronchoscopy, which revealed a bronchoesophageal fistula in the right main bronchus. We reported this rare complication of CCRT in a stage IIIC non-small cell lung cancer patient and reviewed the relevant literature. (*Thorac Med 2022; 37: 325-331*)

Key words: Lung cancer, chemoradiotherapy, bronchoesophageal fistula, tracheoesophageal fistula, adenosquamous carcinoma

¹Division of Pulmonary and Critical Care Medicine, Department of Internal Medicine, Tri-Service General Hospital, National Defense Medical Center, Taipei, Taiwan.

Address reprint requests to: Dr. Chen-Liang Tsai, Division of Pulmonary and Critical Care Medicine, Department of Internal Medicine, Tri-Service General Hospital, National Defense Medical Center, Taipei, Taiwan, No. 325, Sec. 2, Chenggong Rd., Neihu District, Taipei City 11490, Taiwan (R.O.C)

Successful Treatment of latrogenic Tracheal Injury with Stent Placement and Extracorporeal Membrane Oxygenation – A Case Report

Hsien-Chi Liao¹, Jen-Hao Chuang², Wei-Ling Hsiao³, Ke-Cheng Chen⁴

Tracheobronchial injuries are infrequent but potentially life-threatening. latrogenic tracheal rupture after endotracheal intubation is extremely rare. In this report, we present the case of a 16-year-old male who suffered an iatrogenic tracheobronchial injury during multiple trauma treatment after a traffic accident, and who was treated successfully with stent placement and extracorporeal membrane oxygenation. In addition to a literature review, we also discuss post-intubation injuries to the trachea and bronchi and treatment possibilities. (*Thorac Med 2022; 37: 332-338*)

Key words: latrogenic Tracheal Injury, Stent Placement, Extracorporeal Membrane Oxygenation

¹Department of Traumatology, National Taiwan University Hospital and National Taiwan University College of Medicine, No. 7 Chung Shan South Road, Taipei 100, Taiwan, ²Department of Surgery, National Taiwan University Hospital and National Taiwan University College of Medicine, No. 7 Chung Shan South Road, Taipei 100, Taiwan, ³Department of Nursing, National Taiwan University Hospital and National Taiwan University College of Medicine, No. 7 Chung Shan South Road, Taipei 100, Taiwan, ⁴Department of Surgery, National Taiwan University Hospital and National Taiwan University College of Medicine, No. 7 Chung Shan South Road, Taipei 100, Taiwan. Address reprint requests to: Dr. Ke-Cheng Chen, National Taiwan University Hospital and National Taiwan University College of Medicine, No. 7 Chung Shan South Road, Taipei 100, Taiwan University College of Medicine, No. 7 Chung Shan South Road, Taipei 100, Taiwan

Conservative Management of Tracheal Laceration after Blunt Chest Trauma: A Case Report

Yen-Lin Wu¹, Hwai-Luh Chang¹, Yei-San Hsieh¹

Tracheal injuries are rare but fatal. Although the prevalence rate is not high, many patients have died before arriving at the hospital. The sooner a tracheal laceration can be diagnosed, the sooner the likelihood of complications and mortality can be reduced. So far, there is no treatment guideline for tracheobronchial injury. In the past, the treatment of tracheal laceration was based mainly on surgical repair. In this case, the patient was diagnosed with chest contusion, tracheal laceration, rib fractures on both sides combined with pneumothorax, and a 4th thoracic vertebral fracture. We observed that the subcutaneous emphysema and pulmonary air leakage improved after placing chest tubes in both sides. Therefore, we chose tracheotomy as conservative treatment. Through active oral cleaning, secretion suction, and administration of broad-effect antibiotics, the patient's damaged trachea showed significant wound healing. After the airway was completely healed, the patient underwent spinal surgery, and was then discharged from the hospital. Therefore, we suggest conservative treatment for spontaneous wound healing as an alternative for patients who refuse surgery or who are at high risk of complications or mortality due to surgery. (*Thorac Med 2022; 37: 339-343*)

Key words: tracheal laceration, blunt chest trauma

¹Division of Thoracic Surgery, Department of Surgery, Taoyuan General Hospital, Ministry of Health and Welfare, Taoyuan, Taiwan.

Address reprint requests to: Dr. Yen-Lin Wu, Division of Thoracic Surgery, Department of Surgery, Taoyuan General Hospital, Ministry of Health and Welfare, No.1492, Zhongshan Rd., Taoyuan Dist., Taoyuan City 330, Taiwan.

Dilemma of Difficult Airway Management in a Patient with COVID-19: Case Report and Literature Review

Suey-Haur Lee¹, Wen-Feng Fang¹

Aerosol and fomite transmission of SARS-CoV-2 is possible, since the virus can remain infectious in aerosols for hours. This dangerous situation exists, especially, during the intubation and extubation of patients with COVID-19. However, many modalities used for difficult airway management are not suitable for use during the current pandemic. Herein, we report on the dilemma and our experience with difficult airway management in a patient with COVID-19. (*Thorac Med 2022; 37: 344-350*)

Key words: Difficult airway; Covid-19

¹Division of Pulmonary and Critical Care Medicine, Kaohsiung Chang Gung Memorial Hospital, Kaohsiung, Taiwan. Address reprint requests to: Dr. Wen-Feng Fang, Division of Pulmonary and Critical Care Medicine, Kaohsiung Chang Gung Memorial Hospital, Kaohsiung, No. 123, Dapi Rd., Niaosong Dist., Kaohsiung City 833401, Taiwan (R.O.C.).