Thoracic Medicine

Volume 37 • Number 3 • September 2022

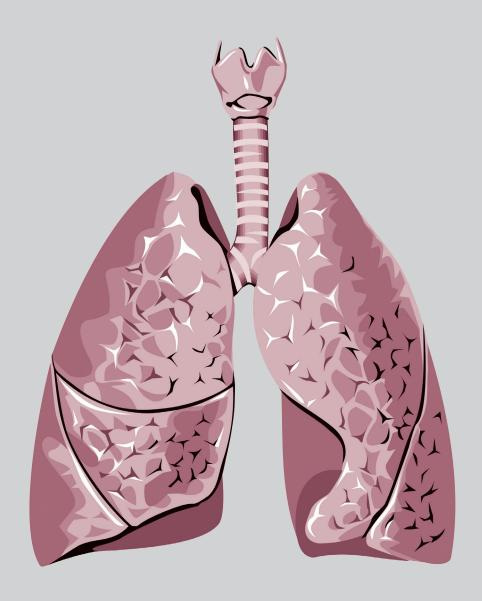

The Official Journal of



Taiwan Society of Pulmonary and Critical Care Medicine





Taiwan Society of Sleep Medicine



Taiwan Society of Tuberculosis and Lung Diseases

Thoracic Medicine

The Official Journal of Taiwan Society of Pulmonary and Critical Care Medicine Taiwan Society for Respiratory Therapy Taiwan Society of Sleep Medicine Taiwan Society of Tuberculosis and Lung Diseases

Publisher

Hao-Chien Wang, M.D., Ph.D., President

Taiwan Society of Pulmonary and Critical Care Medicine

Chia-Chen Chu, Ph.D., RRT, FAARC President

Taiwan Society for Respiratory Therapy

Yi-Wen Huang, M.D., President

Taiwan Society of Tuberculosis and Lung Diseases

Hsueh-Yu Li, M.D., President

Taiwan Society of Sleep Medicine

Editor-in-Chief

Kang-Yun Lee, M.D., Ph.D., Professor

Taipei Medical University-Shuang Ho Hospital, Taiwan

Deputy Editors-in- Chief

Shang-Gin Wu, M.D., Ph.D.

National Taiwan University Hospital, Taiwan

Editorial Board

Section of Pulmonary and Critical Care Medicine

Jin-Yuan Shih, M.D., Professor National Taiwan University Hospital, Taiwan

Gee-Chen Chang, M.D., Professor

Chung Shan Medical University Hospital, Taiwan

Chung-Chi Huang, M.D., Professor

Linkou Chang Gung Memorial Hospital, Taiwan

Kuang-Yao Yang, M.D., Ph.D., Professor

Taipei Veterans General Hospital, Taiwan

Chi-Li Chung, M.D., Ph.D., Associate Professor

Taipei Medical University Hospital, Taiwan

Section of Respiratory Therapy

Hue-Ling Lin, Ph.D. RRT, RN, FAARC, Associate Professor Chang Gung University. Taiwan

I- Chun Chuang, Ph.D., Assistant Professor

Kaohsiung Medical University College of Medicine, Taiwan Jia-Jhen Lu, Ph.D.,

Professor

Fu Jen Catholic University,

Taiwan Shih-Hsing Yang, Ph.D.,

Associate Professor Fu Jen Catholic University, Taiwan

Chin-Jung Liu, Ph.D., Associate Professor

China Medical University, Taiwan

Section of Tuberculosis and Lung Diseases

Jann-Yuan Wang, M.D., Professor

National Taiwan University Hospital, Taiwan

Chen-Yuan Chiang, M.D., Associate Professor

Taipei Municipal Wanfang Hospital, Taiwan

Ming-Chi Yu, M.D., Professor Taipei Municipal Wanfang Hospital. Taiwan

Yi-Wen Huang, M.D., Professor

Changhua Hospital, Ministry of Health & Welfare, Taiwan

Wei-Juin Su, M.D., Professor Taipei Veterans General Hospital. Taiwan

Section of Sleep Medicine

Li- Ang Lee, M.D., Associate Professor

Linkou Chang Gung Memorial Hospital, Taiwan

Pei-Lin Lee, M.D., Assistant Professor

National Taiwan University Hospital. Taiwan

Hsin-Chien Lee, M.D., Associate Professor

Taipei Medical University-Shuang-Ho Hospital, Taiwan

Kun-Ta Chou, M.D., Associate Professor

Taipei Veterans General Hospital, Taiwan

Li-Pang Chuang, M.D., Assistant Professor

Linkou Chang Gung Memorial Hospital. Taiwan

International Editorial Board

Charles L. Daley, M.D., Professor

National Jewish Health Center, Colorado, USA

Chi-Chiu Leung, MBBS, FFPH, FCCP, Professor

Stanley Ho Centre for Emerging Infectious Diseases, Hong Kong, China

Daniel D. Rowley, MSc, RRT-ACCS, RRT-NPS, RPFT, FAARC

University of Virginia Medical Center, Charlottesville, Virginia, U.S.A.

Fang Han, M.D., Professor

Peking University People's Hospital Beijing, China

Huiqing Ge, Ph.D.

Sir Run Run Shaw Hospital, School of Medicine, Zhejiang University Hangzhou, China

J. Brady Scott, Ph.D., RRT-ACCS, AE-C, FAARC, FCCP,

Associate Professor

Rush University, Chicago, Illinois. USA

Kazuhiro Ito, Ph.D., DVM, Honorary Professor

Imperial College London, UK

Kazuo Chin (HWA BOO JIN), M.D., Professor

Graduate School of Medicine, Kyoto University

Masaki Nakane, M.D., Ph.D., Professor

Yamagata University Hospital,

Japan Naricha Chirakalwasan, M.D.,

FAASM, FAPSR, Associate Professor

Faculty of Medicine, Chulalongkorn University, Thailand

Petros C. Karakousis, M.D., Professor

The Johns Hopkins University School of Medicine, USA

Thoracic Medicine

The Official Journal of
Taiwan Society of Pulmonary and Critical Care Medicine
Taiwan Society for Respiratory Therapy
Taiwan Society of Sleep Medicine
Taiwan Society of Tuberculosis and Lung Diseases

Volume



Number



September 2022

CONTENTS

Orginial Articles	
Clinician and Pharmacist Participation in a Multidisciplinary Team-Care Model to Improve the Rate of Correct Inhaler Usage and Medication Adherence in COPD Patients Pei-Chia Mai, Chia-Chen Huang, Ho-Shen Lee, Yu-Feng Wei, Jung-Yueh Chen	
Effect of ALK Fusion Variants on ALK Inhibitor Treatment in Patients with Non-small Cell Lung Cancer: A Systematic Review and Meta-analysis Hsin-Pei Chung, Yu-Chu Ella Chung, Ying-Chih Cheng	166~179
Case Reports	
Inhaled Nitric Oxide in the Management of Severe COVID-19 Pneumonia-related Hypoxemic Respiratory Failure	180~185
Jenn-Yu Wu, Chien-Ting Pan, Sheng-Nan Chang, Chi-Ying Lin, Yen-Fu Chen, Chung-Yu Chen, Juey-Jen Hwang	
Positive Correlation between Pendelluft and Breathing Effort in a Case of Severe Acute Respiratory Distress Syndrome Chien-Ming Chiang, Chien-Yu Lin, Chang-Wen Chen	186~191
Pulmonary Cryptococcosis Presenting with Multiple Cavitary Nodules in an Immunocompetent Patient: a Case Report	192~197
Acute Eosinophilic Pneumonia after Use of E-cigarettes: A Case Report Po-Wei Hu, Fang-Chi Lin	198~204
Endobronchial Actinomycosis — a Case Report Ko-Ling Chien, Chi-Li Chung, Chi-Long Chen	205~210
Successful Management of Tracheobronchial Injury with Endobronchial Stenting in an Adult with Thoracic Trauma Tse-Bin Yang, Hsiu-Ling Cheng, Yun-Hsiang Chan, Shuenn-Wen Kuo	211~216
Pulmonary Amyloidosis Mimicking Multiple Lung Metastasis – A Case Report	217~222
Cheng-Hsiang Chu, Lu-Jen Chen, Yen-Hsiang Huang, Tsung-Ying Yang Interstitial lung Disease in Systemic Sclerosis and Dermatomyositis Overlap Syndrome: A Case Report Di Hung Ting Chan Vin Hung Ning Hung Chan Shu Min Lin	223~229
Pi-Hung Tung, Chen-Yiu Hung, Ning-Hung Chen, Shu-Min Lin Primary Lung Cancer Presenting as Diffuse Tiny Pulmonary Nodules: A Case Report Ming-Hung Chang, Kuo-Hwa Chiang	230~235
Rapid Pulmonary Fibrosis Induced by Oxaliplatin: An Unexpected but Serious Side Effect in Treating Colorectal Cancer Chieh-Lung Chen, Wei-Chih Liao, Shinn-Jye Liang, Chih-Yu Chen, Chih-Yen Tu, Wu-Huei Hsu	236~241
Total Laparoscopic Cruroplasty with Gastropexy Using Unidirectional Barbed Suture for a Giant Hiatal Hernia Xu-Heng Chiang, Shun-Mao Yang, Huan-Jang Ko	242~247
An Unusual Radiographic Pattern of Organizing Pneumonia: A Case Report	248~255

Clinician and Pharmacist Participation in a Multidisciplinary Team-Care Model to Improve the Rate of Correct Inhaler Usage and Medication Adherence in COPD Patients

Pei-Chia Mai¹, Chia-Chen Huang¹, Ho-Shen Lee¹, Yu-Feng Wei^{3,4}, Jung-Yueh Chen^{1,2}

Introduction: Inhaler therapy is a cornerstone of treatment for patients with chronic obstructive pulmonary disease (COPD), and symptomatic patients always need long-term inhaler usage. However, poor therapeutic adherence and poor inhaler usage techniques are challenges to treatment efficacy. The participation of a clinician and a pharmacist in COPD management has been discussed in recent years. Some previous studies have provided evidence that such models could have positive effects on medication adherence and correct inhaler usage.

Methods: This was a single-center study conducted in southern Taiwan. The COPD care service was provided by a multidisciplinary team, including a clinician, a pharmacist and a case manager as the core members. Patients with COPD (group B, C or D) were enrolled into the intervention group (clinician and pharmacist care service model) or the control group (standard care). We evaluated the patients' inhaler use technique and medication adherence by assessing the percentage of inhalation steps performed correctly and using the Morisky Medication Adherence Scale (MMAS-8), respectively, at both baseline and 12 months after study enrollment.

Results: A total of 692 patients with stable COPD were recruited for our study; 118 patients (17%) were enrolled into the intervention group and 574 patients (83%) into the standard care group. The intervention group showed significant improvement in their inhaler technique total score compared with the standard care group (92.7±10.4 vs 88.5±13.4, P<0.01). Medication adherence was also improved in the intervention group (percentage of high adherence patients increased from 22 (18.6%) to 26 (22%)). However, there was no significant improvement in the rate of correct inhaler usage after a 12-month interval in both groups.

Conclusion: The multidisciplinary team-care model, with clinician and pharmacist participation, may result in improvement in inhaler usage and medication adherence in patients with COPD. In the intervention group, there was similar correct inhaler usage with all of the different devices. (*Thorac Med 2022; 37: 154-165*)

Key words: Chronic obstructive pulmonary disease; multidisciplinary team-care model; inhaler technique; inhaler adherence

Effect of ALK Fusion Variants on ALK Inhibitor Treatment in Patients with Non-small Cell Lung Cancer: A Systematic Review and Meta-analysis

Hsin-Pei Chung^{1,2}, Yu-Chu Ella Chung³, Ying-Chih Cheng^{4,5}

Background: Echinoderm microtubule-associated protein-like 4 (EML)-anaplastic lymphoma kinase (ALK) rearrangement variants have been shown to influence the treatment outcomes of tyrosine kinase inhibitors (TKI). However, due to small sample sizes and differences in methodology between previous studies, the results are still inconclusive. Therefore, the aim of this study was to investigate the association between EML4-ALK fusion variants and ALK inhibitor treatment outcomes using a meta-analysis approach.

Methods: We systematically searched 5 electronic databases, including PubMed, the Cochrane Library, Embase, Medline, and ClinicalTrials.gov, for clinical trial publications. *EML4-ALK* fusion variants were categorized into 2 subtypes: (1) *ALK* variant 1 carriers and non-variant 1 carriers; and (2) long form and short form. Clinical efficacy outcomes including objective response rate (ORR), disease control rate (DCR) and progression-free survival (PFS) were analyzed. A random-effects model was applied to aggregate risk ratios. Sensitivity and funnel plot analyses were also conducted to clarify possible bias in the meta-analysis process.

Results: No significant results were observed in the association between variants and ORR. There was no significant difference in DCR, except for a trend toward the long form group. However, there was a significant improvement in PFS in the *ALK* variant 1 carriers and in the long form group. Overall, no obvious bias was derived from a single study or publication process.

Conclusion: The current study suggests that *EML4-ALK* variants affect PFS with *ALK* inhibitor treatment. Future *TKI* therapeutic strategies with a focus on personalized medicine should be developed. *(Thorac Med 2022; 37: 166-179)*

Key words: EML4-ALK variant 1, EML4-ALK non-variant 1, long form variant, short form variant, ALK TKI, ALK-positive NSCLC

Address reprint requests to: Dr. Ying-Chih Cheng, Department of Psychiatry, China Medical University Hsinchu Hospital, China Medical University, No.199, Sec. 1, Singlong Rd., Jhubei City, Hsinchu County 302056, Taiwan

¹Division of Pulmonary and Critical Care Medicine, MacKay Memorial Hospital, Taipei, Taiwan, ²Department of Medicine, MacKay Medical College, New Taipei City, Taiwan, ³Center for Neuropsychiatric Research, National Health Research Institutes, Miaoli, Taiwan, ⁴Department of Psychiatry, China Medical University Hsinchu Hospital, China Medical University, Hsinchu, Taiwan, ⁵Department of Public Health and Institute of Epidemiology and Preventive Medicine, College of Public Health, National Taiwan University, Taipei, Taiwan.

Inhaled Nitric Oxide in the Management of Severe COVID-19 Pneumonia-related Hypoxemic Respiratory Failure

Jenn-Yu Wu^{1,2}, Chien-Ting Pan³, Sheng-Nan Chang^{2,3}, Chi-Ying Lin⁴, Yen-Fu Chen^{1,2}, Chung-Yu Chen^{1,2}, Juey-Jen Hwang^{2,3}

Previous experience with the 2003 Severe Acute Respiratory Syndrome Coronavirus (SARS-CoV) infection suggested the potential role of inhaled nitric oxide (NO) as a supportive measure for patients with respiratory failure. Treatment with inhaled NO reversed pulmonary hypertension, improved severe hypoxemia, and shortened the length of ventilator support in severe SARS patients. Inhaled NO can reduce inflammatory cell-mediated lung injury and lower pulmonary vascular resistance. Clinical use of inhaled NO may become an alternate treatment before extracorporeal membrane oxygenation for the management of acute respiratory distress syndrome in patients with COVID-19. Two patients with severe COVID-19 pneumonia-related hypoxemic respiratory failure were intubated with mechanical ventilator support and were treated with inhaled NO in our hospital. The patients showed improvement in oxygenation and were weaned successfully from the mechanical ventilator. (*Thorac Med 2022; 37: 180-185*)

Key words: COVID-19; respiratory failure; inhaled nitric oxide; critical care

¹Division of Pulmonary and Critical Care Medicine, Department of Internal Medicine, National Taiwan University Hospital Yunlin Branch, Douliou, Yunlin, Taiwan, ²Department of Internal Medicine, National Taiwan University Hospital and College of Medicine, National Taiwan University, Taipei, Taiwan, ³Division of Cardiology, Department of Internal Medicine, National Taiwan University Hospital Yunlin Branch, Douliou, Yunlin, Taiwan, ⁴Division of Infectious Disease, Department of Internal Medicine, National Taiwan University Hospital Yunlin Branch, Douliou, Yunlin, Taiwan.

Address reprint requests to: Dr. Chung-Yu Chen, Department of Internal Medicine, National Taiwan University Hospital Yunlin Branch, Yunlin County, Taiwan, No. 579, Sec. 2, Yunlin Road, Douliou City, Yunlin County, 640, Taiwan

Positive Correlation between Pendelluft and Breathing Effort in a Case of Severe Acute Respiratory Distress Syndrome

Chien-Ming Chiang¹, Chien-Yu Lin², Chang-Wen Chen²

Sedation and paralysis are often required for patients with moderate to severe acute respiratory distress syndrome. Daily interruption of sedation and paralysis is a standard of care in the current concept. However, physicians may be concerned that the excessive breathing effort generated by the patients themselves following discontinuation of a muscle relaxant could be harmful. The phenomenon of pendelluft is hypothesized to be associated with such hazards, but the association of pendelluft and breathing effort has not been well established. Here, we report a patient with severe acute respiratory distress syndrome who underwent an electrical impedance tomography recording with simultaneous esophageal manometry monitoring during daily interruption of sedation and paralysis. A positive correlation between the volume of pendelluft, the global inhomogeneity index and breathing effort was noted. (*Thorac Med 2022; 37: 186-191*)

Key words: pendelluft, acute respiratory distress syndrome (ARDS), electrical impedance tomography (EIT)

¹Department of Internal Medicine, National Cheng Kung University Hospital, ²Division of Pulmonary Medicine, Department of Internal Medicine, National Cheng Kung University Hospital.

Address reprint requests to: Dr. Chang-Wen Chen, Division of Pulmonary Medicine, Department of Internal Medicine, National Cheng Kung University Hospital, No.138, Sheng Li Road, Tainan, Taiwan

Pulmonary Cryptococcosis Presenting with Multiple Cavitary Nodules in an Immunocompetent Patient: a Case Report

Sheng-Wei Gao¹, Erh-Lun Chen¹

Pulmonary cryptococcosis can occur in immunocompetent individuals, and most are asymptomatic. We report a 48-year-old male without significant underlying risk factors who presented with multiple nodules scattered in the lung parenchyma and several eccentric cavities with an irregular wall in the bilateral upper lobes and right lower lobe. Broncho-alveolar lavage culture yielded Cryptococcus grubii. High-risk patients, including patients with diabetes, immunosuppressed patients, and patients with T lymphocyte deficiency, leukemia, AIDS or other immunodeficiencies, are the most common groups to develop pulmonary cryptococcosis infection. Similar to our patient, immunocompetent hosts with pulmonary cryptococcosis may present a wide variety of radiographic abnormalities, including nodules and cavitation. (*Thorac Med 2022; 37: 192-197*)

Key words: immunocompetent patient, pulmonary cryptococcosis

¹Division of Chest Medicine, Department of Internal Medicine, Tungs' Taichung Metroharbor Hospital, Taichung, Taiwan.

Address reprint requests to: Dr. Erh-Lun Chen, Division of Chest Medicine, Department of Internal Medicine, Tungs' Taichung Metroharbor Hospital, No. 699, Sec. 8, Taiwan Blvd., Wuqi Dist., Taichung City 435, Taiwan (R.O.C)

Acute Eosinophilic Pneumonia after Use of E-cigarettes: A Case Report

Po-Wei Hu¹, Fang-Chi Lin¹

Use of electronic cigarettes (e-cigarettes) can have serious adverse effects on the respiratory tract. This is termed e-cigarette or vaping product use associated lung injury (EVALI). EVALI involves more than 1 mechanism, and reflects a spectrum of disease processes. Acute eosinophilic pneumonitis (AEP) is a relatively uncommon pattern of EVALI. Here, we reported a previously healthy young man who developed AEP following vaping for 4 months. (*Thorac Med 2022; 37: 198-204*)

Key words: e-cigarette, vape, e-cigarette or vaping product use associated lung injury (EVALI), acute eosinophilic pneumonia (AEP)

¹Department of Chest Medicine, Taipei Veterans General Hospital, Taipei, Taiwan, R.O.C. Address reprint requests to: Dr. Fang-Chi Lin, Department of Chest Medicine, Taipei Veterans General Hospital, Taipei, Taiwan

Endobronchial Actinomycosis — a Case Report

Ko-Ling Chien¹, Chi-Li Chung^{1,2}, Chi-Long Chen³

Endobronchial actinomycosis is a rare manifestation of thoracic actinomycotic infection that can mimic malignancy, tuberculosis, fungal infection or lung abscess, and thus usually leads to a misdiagnosis. Here, we reported an unusual case of actinomycosis with endobronchial involvement that was initially misdiagnosed as a lung abscess with organizing pneumonia. Endobronchial actinomycosis was confirmed by bronchial pathology, and the patient was treated successfully with a 6-month course of antibiotics, showing both marked symptomatic and image improvement. The follow-up bronchoscopic image revealed nearly total resolution of the endobronchial nodule and no evidence of obscure abnormalities. This case highlights the critical role of bronchoscopy, rather than conventional chest computed tomography only, in the definite diagnosis of endobronchial actinomycosis. Repeated bronchoscopy following treatment is mandatory, given the close association of endobronchial actinomycosis with a broncholith, inhaled foreign body and lung cancer. (*Thorac Med 2022; 37: 205-210*)

Key words: pulmonary actinomycosis, endobronchial actinomycosis, bronchoscopy

¹Division of Pulmonary Medicine, Department of Internal Medicine, Taipei Medical University Hospital, Taipei, Taiwan, ²School of Respiratory Therapy, College of Medicine, Taipei Medical University, Taipei, Taiwan, ³Department of Pathology, Taipei Medical University Hospital, Taipei, Taiwan.

Address reprint requests to: Dr. Chi-Li Chung, Division of Pulmonary Medicine, Department of Internal Medicine, Taipei Medical University Hospital, No.252, Wusing St., Sinyi Dist., Taipei City 110301, Taiwan (R.O.C.)

Successful Management of Tracheobronchial Injury with Endobronchial Stenting in an Adult with Thoracic Trauma

Tse-Bin Yang¹, Hsiu-Ling Cheng², Yun-Hsiang Chan¹, Shuenn-Wen Kuo³

Tracheobronchial injury (TBI) is a serious condition caused by blunt or penetrating trauma. Prompt diagnosis after the initial insult can sometimes be difficult due to subtle airleakage. The management of TBI includes conservative treatment, endobronchial stenting and surgical repair. Here, we describe the case of a 27-year-old man who suffered from thoracic trauma with TBI and who was successfully managed with endobronchial stenting. (Thorac Med 2022; 37: 211-216)

Key words: tracheobronchial injury, pneumothorax, pneumomediastinum, endobronchial stenting

¹Division of Chest Medicine, Department of Internal Medicine, Taipei City Hospital Renai Branch, ²Department of Thoracic Surgery, Taipei City Hospital Renai Branch, ³Department of Thoracic Surgery, National Taiwan University Hospital.

Address reprint requests to: Dr. Tse-Bin Yang, Division of Chest Medicine, Department of Internal Medicine, Taipei City Hospital Renai Branch, 2F., No. 70, Sec. 3, Xinsheng N. Rd., Zhongshan Dist., Taipei City 104, Taiwan (R.O.C.)

Pulmonary Amyloidosis Mimicking Multiple Lung Metastasis – A Case Report

Cheng-Hsiang Chu¹, Lu-Jen Chen², Yen-Hsiang Huang¹, Tsung-Ying Yang¹

Pulmonary amyloidosis was previously recognized as a benign disorder. However, both its clinical and its radiologic presentations could mimic malignancies. We reported the case of a 76-year-old woman with the initial presentation of a tongue tumor 8 years ago, and who developed progressive dyspnea on exertion 2 years previous to this evaluation. The chest X-ray and computed tomography (CT) scan of the chest showed multiple lung nodules. The patient was told she likely had stage IV tongue cancer with lung metastasis, but she declined any biopsy. However, massive hemoptysis occurred, complicated with respiratory failure, so she was referred for further surveillance and treatment. The follow-up CT of the chest revealed increasing numbers and sizes of calcifications, consolidations, cystic lesions and slow-growing nodules. Pulmonary amyloidosis was highly suspected, so tissue proof was strongly suggested. The patient finally agreed to undergo tissue biopsy, and the pathologic report confirmed the diagnosis of amyloidosis. (*Thorac Med 2022; 37: 217-222*)

Key words: Pulmonary amyloidosis; hemoptysis

¹Division of Chest Medicine, Department of Internal Medicine, Taichung Veterans General Hospital, Taichung, Taiwan, ²Department of Pathology and Laboratory Medicine, Taichung Veterans General Hospital, Taichung, Taiwan. Address reprint requests to: Dr. Yen-Hsiang Huang, Division of Chest Medicine, Department of Internal Medicine, Taichung Veterans General Hospital, 1650 Taiwan Boulevard Sect. 4, Taichung, Taiwan 40705

Interstitial lung Disease in Systemic Sclerosis and Dermatomyositis Overlap Syndrome: A Case Report

Pi-Hung Tung¹, Chen-Yiu Hung¹, Ning-Hung Chen^{1,2,4}, Shu-Min Lin^{1,2,3}

Connective tissue diseases (CTDs) are frequently associated with interstitial lung disease (ILD), which significantly impacts morbidity and mortality. Organizing pneumonia is a clinical, radiological and histological entity that is classified as an ILD. We report a 68-year-old woman who presented bilateral lower lung consolidation on radiologic imaging, that later progressed to respiratory failure. The lung tissue biopsy pathology showed organizing pneumonia. In addition, the patient had progressive muscle weakness in all 4 limbs. Further investigation revealed a high antinuclear antibodies titer and a positive finding on the myositis panel. Steroid and immunosuppressive agents were used to treat the CTD-ILD; extubation was performed after the patient's clinical condition improved. This report focused on the characteristics of radiological findings and our experience in treating CTD-ILD. *(Thorac Med 2022; 37: 223-229)*

Key words: Connective tissue disease, interstitial lung disease, systemic sclerosis, dermatomyositis

¹Department of Thoracic Medicine, Chang Gung Memorial Hospital, Chang Gung University College of Medicine, Taipei, Taiwan, ²Department of Respiratory Therapy, Chang Gung Memorial Hospital, Chang Gung University, School of Medicine, Taipei, Taiwan, ³School of Medicine, Chang Gung University, Taoyuan, Taiwan, ⁴School of Traditional Chinese Medicine, Chang Gung University, Taoyuan, Taiwan.

Address reprint requests to: Dr. Pi-Hung Tung, Department of Thoracic Medicine, Chang Gung Memorial Hospital, Chang Gung University College of Medicine, Mailing address: No.5, Fusing St., Gueishan Township, Taoyuan County 333, Taiwan (R.O.C.).

Primary Lung Cancer Presenting as Diffuse Tiny Pulmonary Nodules: A Case Report

Ming-Hung Chang¹, Kuo-Hwa Chiang¹

Primary lung cancer seldom appears as a radiologic pattern with diffuse tiny pulmonary nodules, which may mimic miliary tuberculosis or other malignancies of hematogenous metastatic origin. We report the case of a 57-year-old female patient who was a non-smoker. The initial radiologic image study showed diffuse tiny pulmonary nodules, and the final pathologic study revealed primary lung adenocarcinoma with an epidermal growth factor receptor mutation. This unique radiologic pattern is a diagnostic challenge and further histologic evidence is important for the definitive diagnosis. (*Thorac Med 2022; 37: 230-235*)

Key words: Lung cancer, adenocarcinoma, miliary metastasis, miliary intrapulmonary carcinomatosis

¹Department of Internal Medicine, Division of Chest Medicine, Chi Mei Hospital, Tainan City, Taiwan. Address reprint requests to: Dr. Kuo-Hwa Chiang, Division of Chest Medicine, Department of Internal Medicine, Chi Mei Hospital, No.901, Zhonghua Rd., Yongkang Dist., Tainan City 710, Taiwan (R.O.C.)

Rapid Pulmonary Fibrosis Induced by Oxaliplatin: An Unexpected but Serious Side Effect in Treating Colorectal Cancer

Chieh-Lung Chen¹, Wei-Chih Liao^{1,2,3}, Shinn-Jye Liang¹, Chih-Yu Chen¹, Chih-Yen Tu^{1,3}, Wu-Huei Hsu¹

Drug-induced pulmonary fibrosis is a rare but serious side effect caused by chronic administration of certain drugs, and its actual incidence is unknown. There is an increasing number of reports in the literature on the association of oxaliplatin with pulmonary toxicity. Discontinuation of oxaliplatin often results in clinical and radiological improvement of mild disease. However, most cases of oxaliplatin-induced pulmonary fibrosis had a rapid and fatal course. The efficacy of systemic corticosteroids, antioxidant agents, or anti-fibrotic agents remains unclear. Herein, we present a rare case of rapid pulmonary fibrosis induced by oxaliplatin in a patient who received 11 courses of chemotherapy with 5-fluorouracil, leucovorin, and oxaliplatin (FOLFOX) as adjuvant treatment for resected colorectal cancer, and review the literatureis. (*Thorac Med 2022; 37: 236-241*)

Key words: Pulmonary fibrosis, oxaliplatin, FOLFOX, colorectal cancer

¹Division of Pulmonary and Critical Care Medicine, Department of Internal Medicine, China Medical University Hospital, Taichung, Taiwan, ²Department of Internal Medicine, Hyperbaric Oxygen Therapy Center, China Medical University Hospital, Taichung, Taiwan, ³School of Medicine, China Medical University, Taichung, Taiwan. Address reprint requests to: Dr. Chih-Yu Chen, Department of Internal Medicine, China Medical University Hospital, No. 2, Yude Road, Taichung, Taiwan

Total Laparoscopic Cruroplasty with Gastropexy Using Unidirectional Barbed Suture for a Giant Hiatal Hernia

Xu-Heng Chiang¹, Shun-Mao Yang², Huan-Jang Ko²

The interrupted knot-tying suture is conventionally used in formal hiatal hernia repair, which consists of cruroplasty and gastropexy. The use of the unidirectional barbed suture is still uncommon in this field. Despite the limited data, barbed suture has been reported as safe and effective in cruroplasty. Here, we describe a case of giant hiatal hernia treated with total laparoscopic reduction of the hiatal hernia, followed by cruroplasty and gastropexy using unidirectional barbed suture. Use of a unidirectional barbed suture during the procedure is completely feasible and time-efficient. (*Thorac Med 2022; 37: 242-247*)

Key words: Barbed suture, V-Loc, hiatal hernia, cruroplasty, gastropexy

¹Division of Thoracic Surgery, Department of Surgery, National Taiwan University Hospital, Yun-Lin Branch, ²Division of Thoracic Surgery, Department of Surgery, National Taiwan University Hospital, Hsin-Chu Branch. Address reprint requests to: Dr. Shun-Mao Yang, Department of Surgery, National Taiwan University Hospital

An Unusual Radiographic Pattern of Organizing Pneumonia: A Case Report

Shu-Hung Kuo^{1,2}, Chen-Tu Wu³, Chao-Chi Ho¹

Organizing pneumonia (OP) is classified as an interstitial lung disease characterized by intra-alveolar granulation tissue. Common clinical presentations of OP include shortness of breath, non-productive cough, fever, malaise, and other nonspecific symptoms, but some cases of OP can be totally asymptomatic. Typical radiographic findings of OP on chest radiographs and computed tomography (CT) scans are multifocal consolidations at the bilateral and peripheral lungs, which are sometimes migratory. Distinguishing OP from other differential diagnoses, such as malignancy or infection, is quite challenging.

We report the case of a 78-year-old man with productive cough for several months. His chest radiograph showed patchy consolidations with a central distribution in the bilateral hilar area. Chest CT demonstrated peribronchovascular consolidations in the bilateral central lungs with enlarged mediastinal lymph nodes. Based on the imaging findings, the first impression was lung cancer or lymphoma. The histopathologic diagnosis of OP was finally confirmed using surgical biopsy. The patient was treated as having cryptogenic OP because no obvious secondary cause was found. There was almost complete remission of the bilateral lesions after corticosteroid therapy. (*Thorac Med 2022; 37: 248-255*)

Key words: Organizing pneumonia, bilateral patchy pulmonary consolidations, video-assisted thoracoscopic surgery

¹Division of Pulmonary and Critical Care Medicine, Department of Internal Medicine, National Taiwan, ²University Hospital and College of Medicine, National Taiwan University, Taipei, Taiwan, ³Department of Pathology, National Taiwan University Hospital and College of Medicine, National Taiwan University, Taipei, Taiwan. Address reprint requests to: Dr. Chao-Chi Ho, Division of Pulmonary and Critical Care Medicine, Department of Internal Medicine National Taiwan University Hospital, No. 7, Chung-Shan South Road, Taipei 100, Taiwan