

Pulmonary Nodule and Mass

白冠王醫師 Kuan-Jen Bai MD 臺北醫學大學醫學院呼吸治療學系 教授 臺北市立萬芳醫院 胸腔醫學中心 主任



Pulmonary nodule and mass

- Circumscribed intrathoracic opacity
- Mass: greater than 3cm in diameter
- Solitary vs. multiple nodules
- Benign vs. malignant lesions



Differential diagnosis of solitary pulmonary nodule and mass

- - Malignant tumors
 - Benign tumors
- ✓ Inflammatory
 - Infectious disease
 - Noninfectious disease
- Congenital
- ✓ Miscellaneous
- Mimics (pseudotumor)

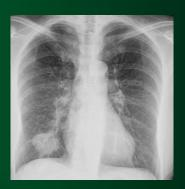

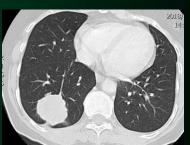

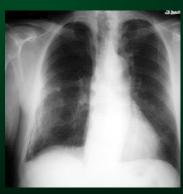

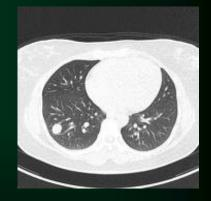



- ▼ Basic information
- ✓ Location
- Shape and Margin
- Density and calcification
- ∨ Cavitation
- ▼ Doubling time

- Accompanying signs
 - Relationship to hilum
 - Satellite lesions
 - Pleural or pericardial effusion
 - Lesions of other thoracic organs

Table 2. Distribution of etiology of solid pulmonary nodules in a cohort of 242 HIV positive patients (16).

Diagnoses	Patients with
	nodules, No. [87]
Bacterial pneumonia	30
Pneumocystis Carinii pneumonia (PCP)	3
Lymphoma	10
Tuberculosis	14
Kaposi's sarcoma	11
Non-tuberculous mycobacteria	4
Aspergillus pneumonia	3
Lung cancer	4
Cytomegalovirus	0
Other	8



- ▼ Basic information
- ✓ Location
- Shape and Margin
- Density and calcification
- ∨ Cavitation
- ▼ Doubling time

- Accompanying signs
 - Relationship to hilum
 - Satellite lesions
 - Pleural or pericardial effusion
 - Lesions of other thoracic organs

Missed Lung Cancers

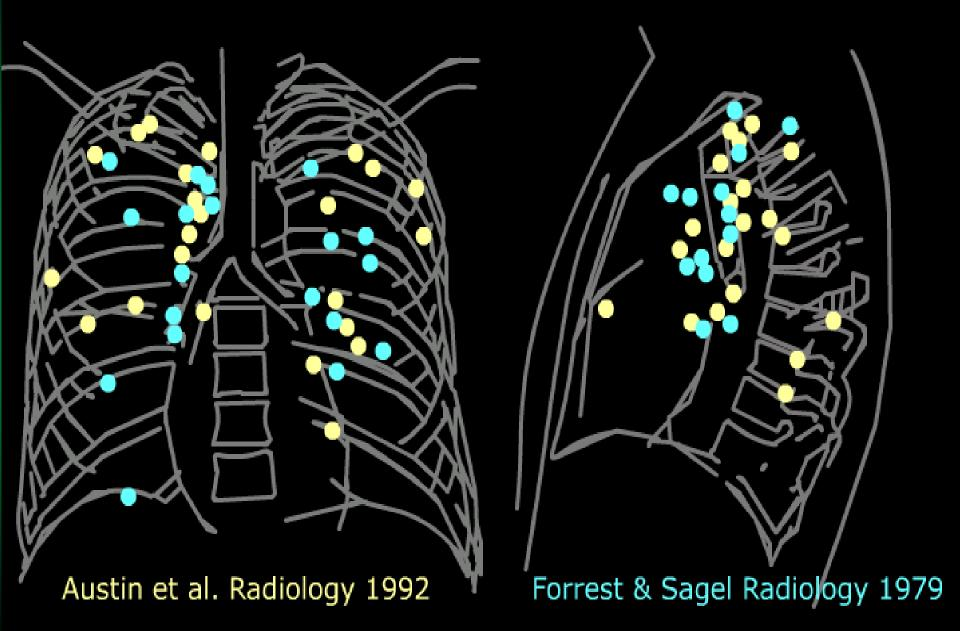

Lawyer Zone

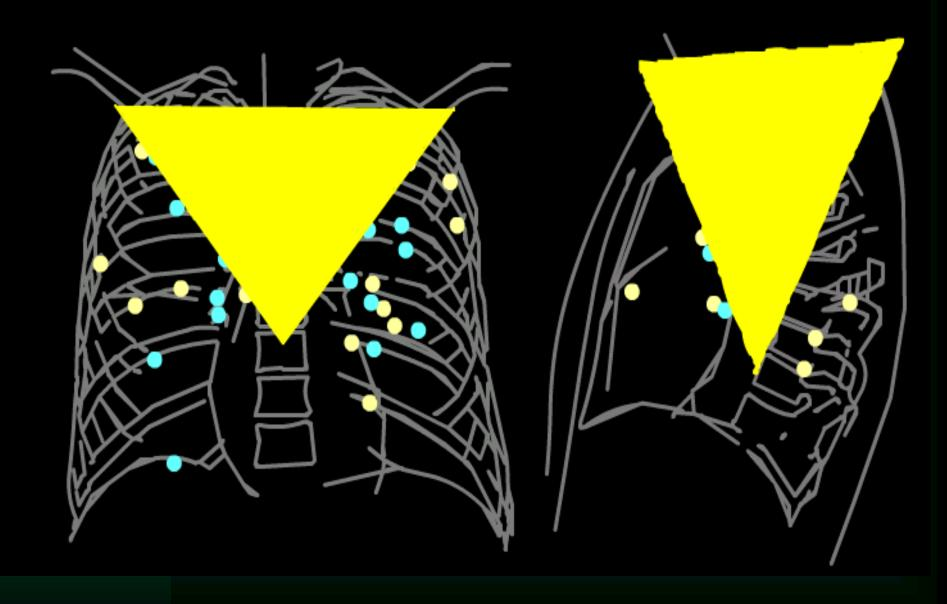

81 y/o male patient, urosepsis with septic shock

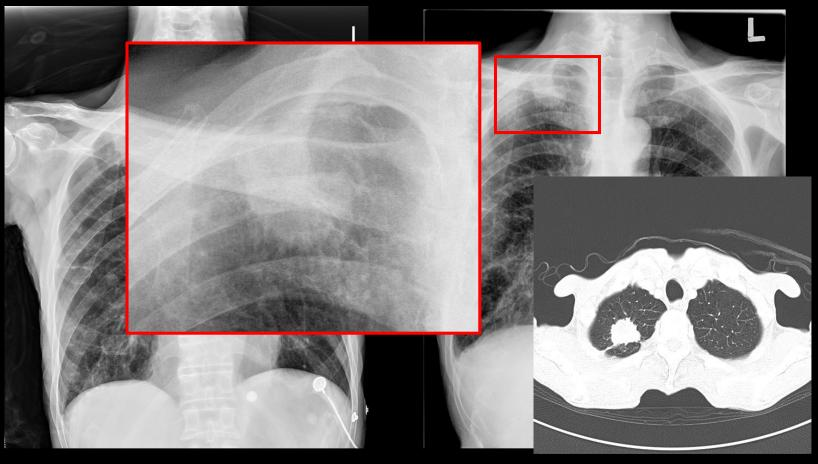

2018/12 2019/1

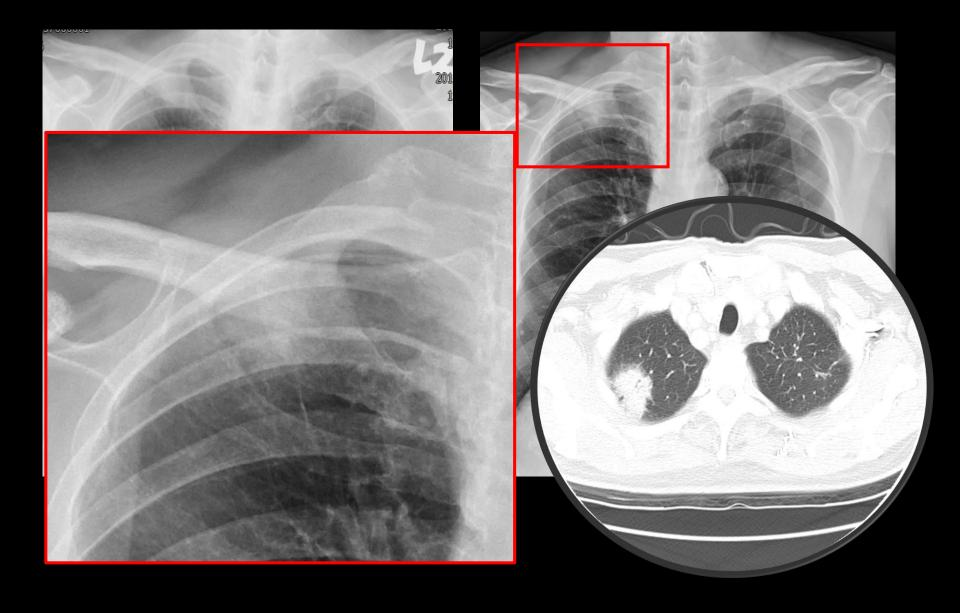

62 y/o male patient, productive cough and dizziness for 1 month

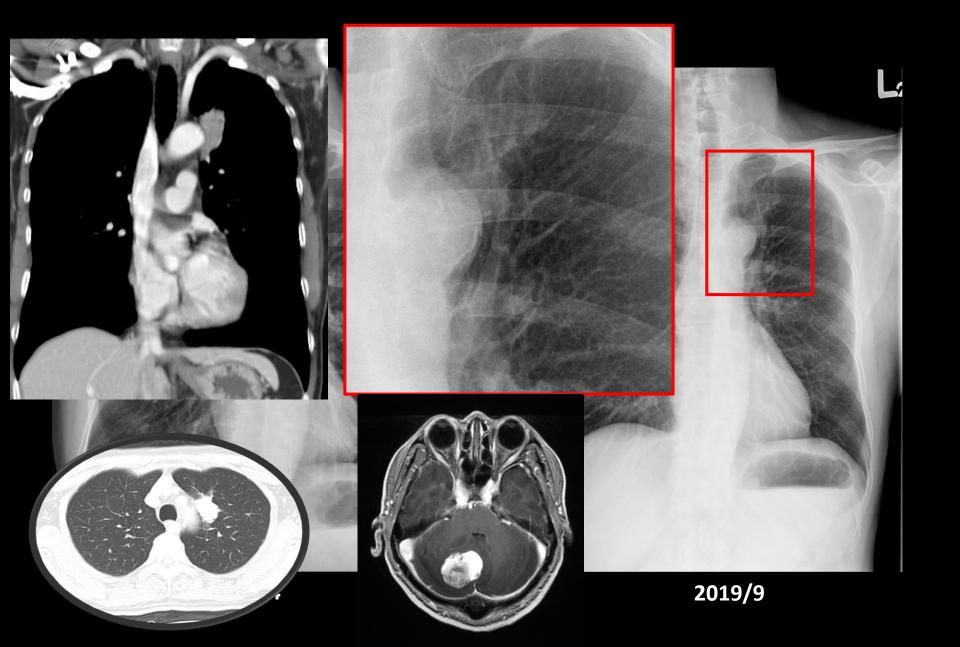

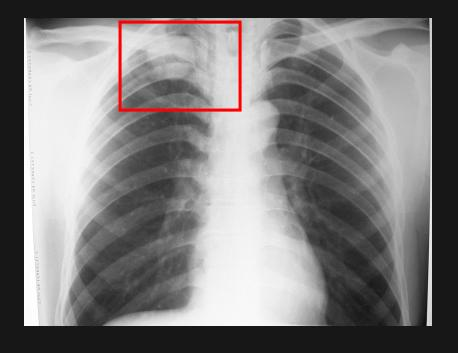

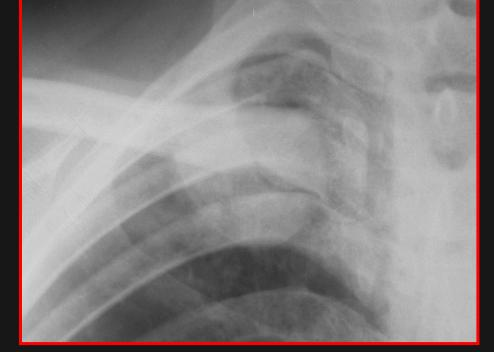

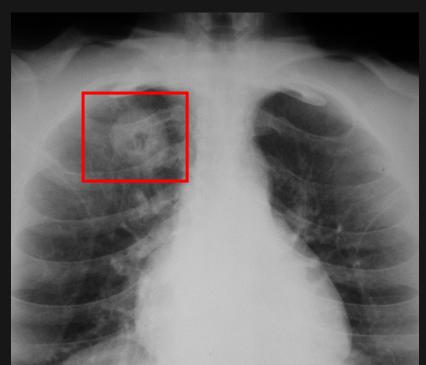

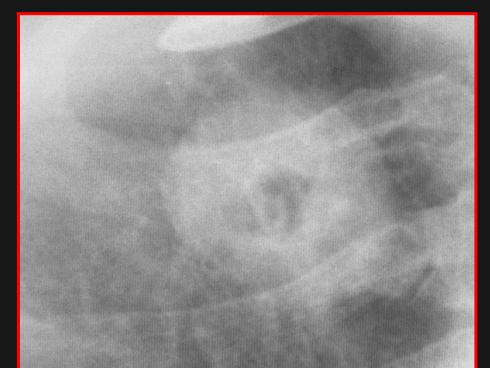

75 y/o female patient, cough for 2 weeks

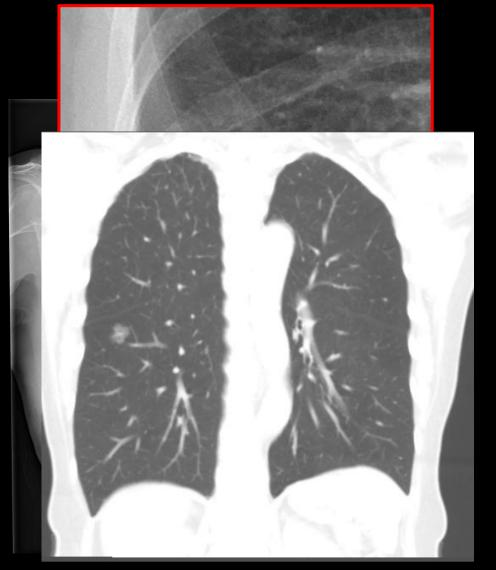

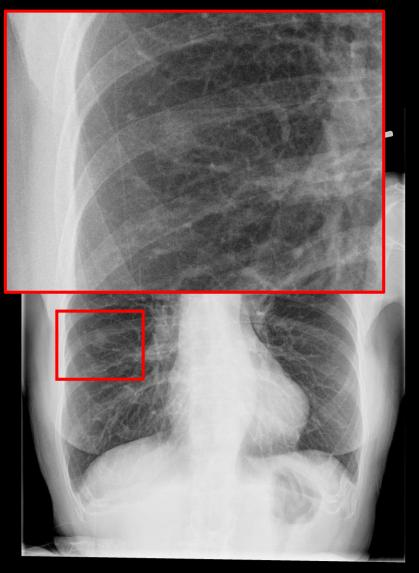

2019/11

2021/3

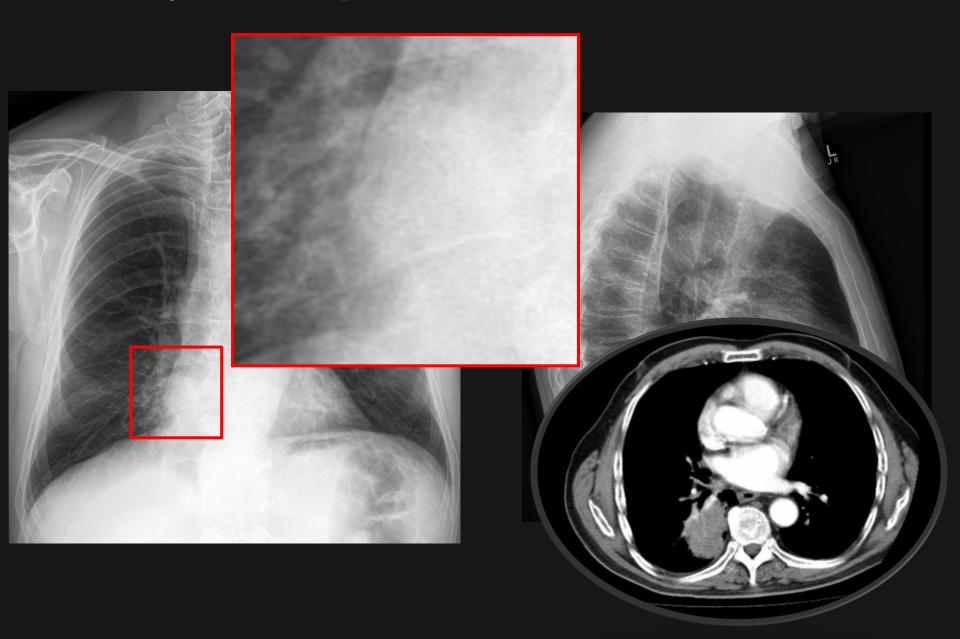

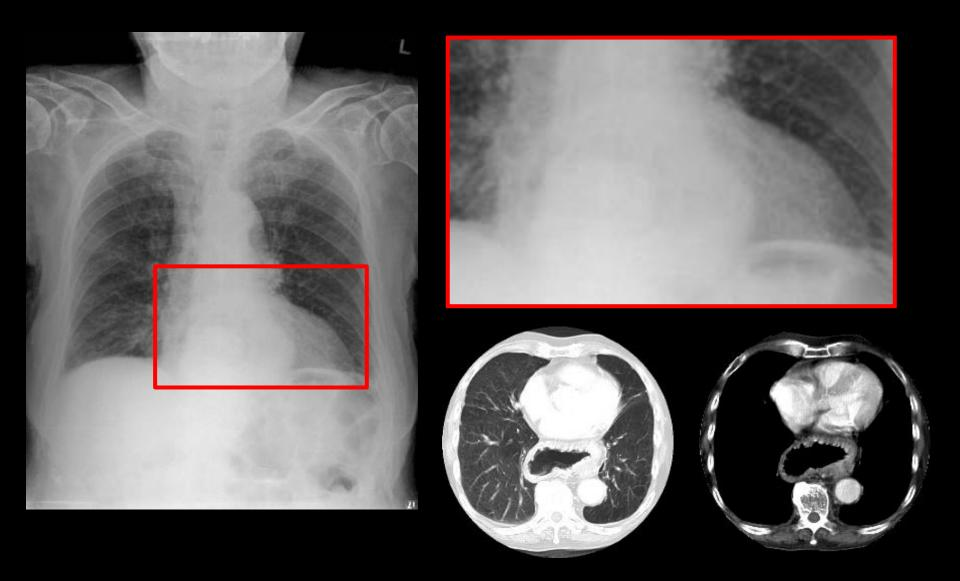

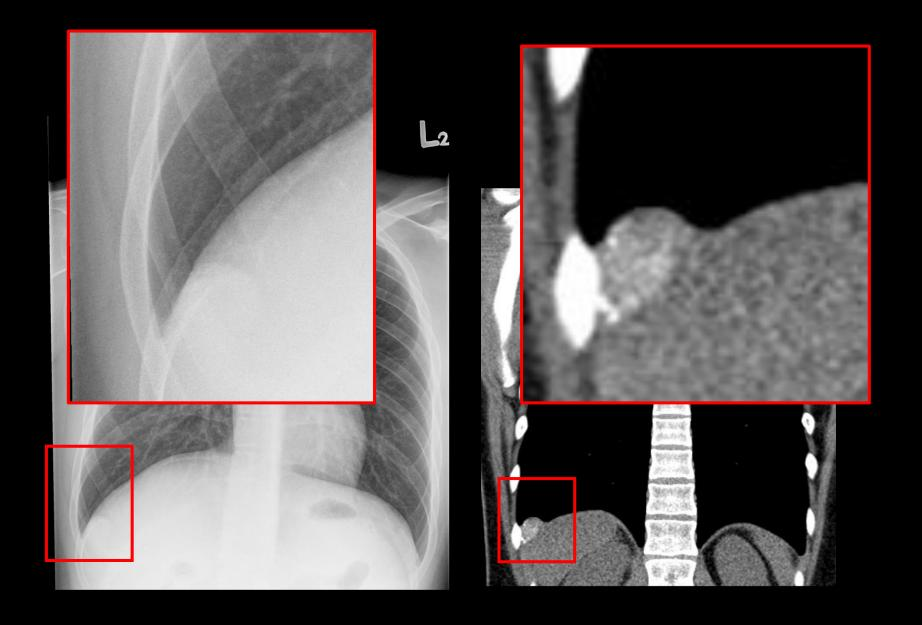



- ▼ Basic information
- ✓ Location
- Shape and Margin
- Density and calcification
- ✓ Cavitation
- ▼ Doubling time

- Accompanying signs
 - Relationship to hilum
 - Satellite lesions
 - Pleural or pericardial effusion
 - Lesions of other thoracic organs

Shape and margin

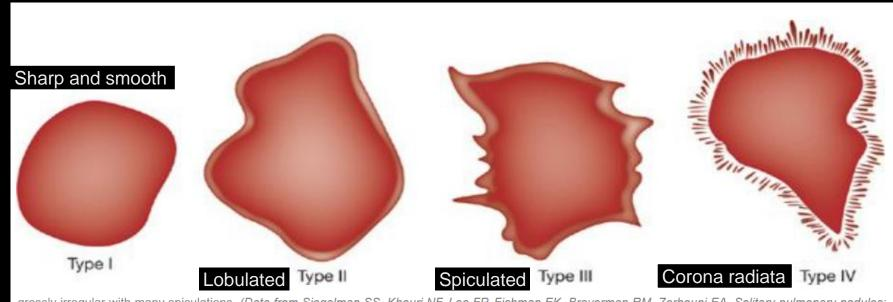

grossly irregular with many spiculations. (Data from Siegelman SS, Khouri NF, Leo FP, Fishman EK, Braverman RM, Zerhouni EA. Solitary pulmonary nodules: CT assessment. Radiology. 1986;160(2):307–312.)

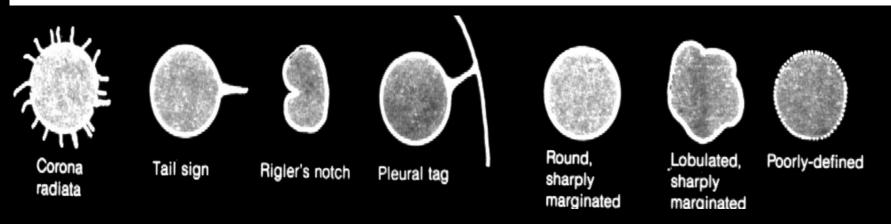

New Classification of Small Pulmonary Nodules by Margin Characteristics on Highresolution CT

Kiyomi Furuya, S. Murayama, H. Soeda, J. Murakami, Y. Ichinose, H. Ya Y. Katsuda, M. Koga & K. Masuda



Type 1: round



Type 2: lobulated



Type 3: densely spiculated



Type 4: ragged



Type 5: tentacle or polygonal



Type 6: halo

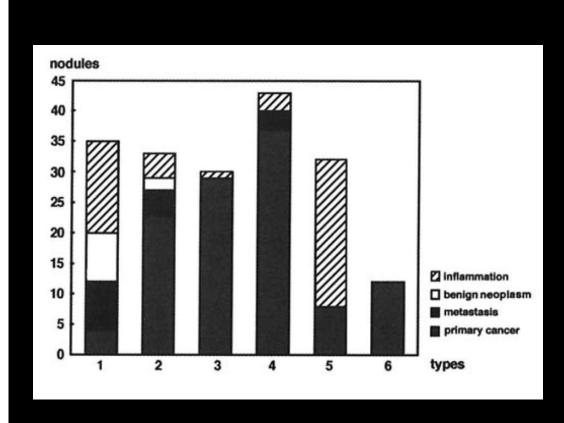

Peri-fissural Nodules (PFN)

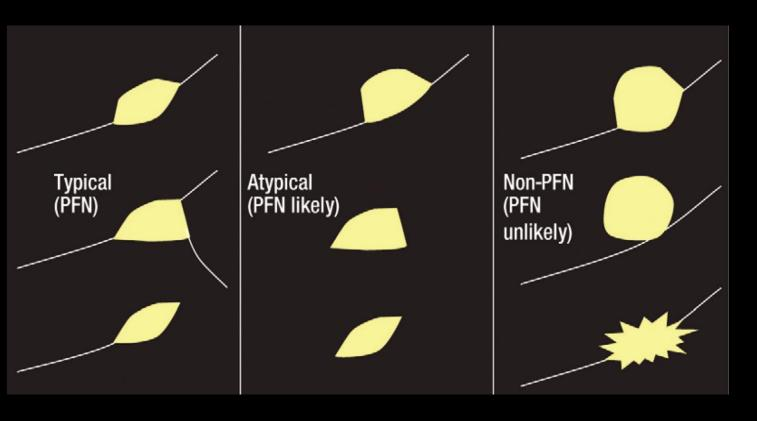

- 919 of 4026 detected nodules fulfilled the pre-defined criteria for a typical or atypical PFN
- None of these PFNs (typical and atypical)proved to be malignant during the 5.5-year follow-up.

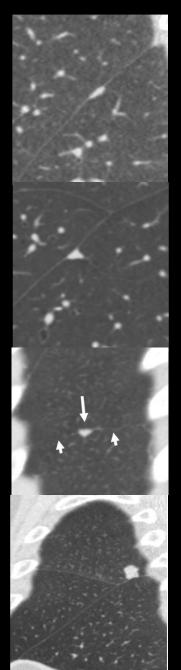

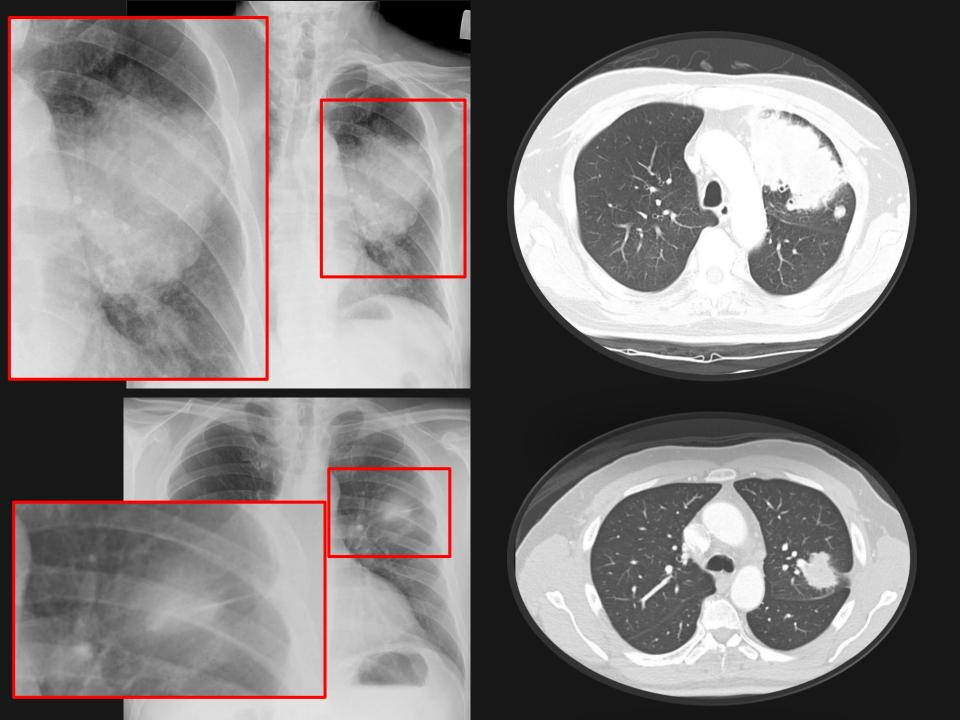

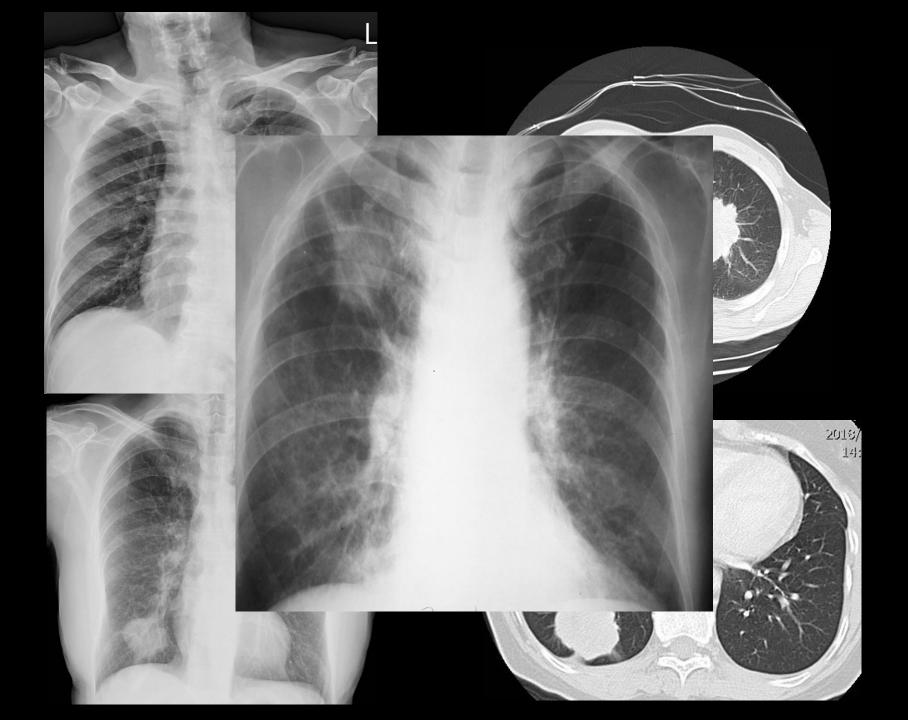

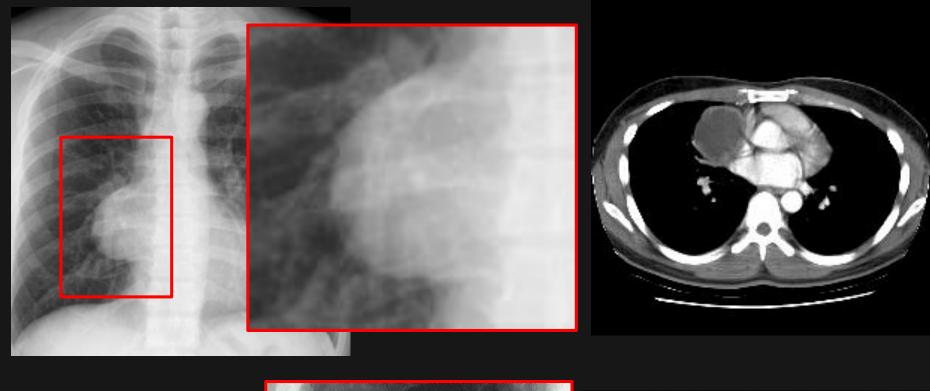

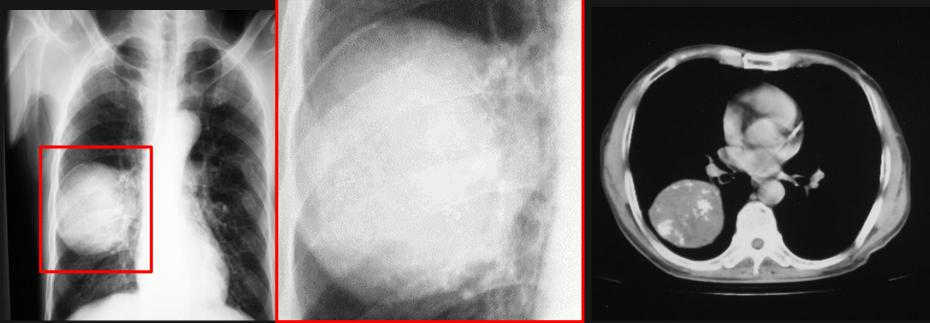

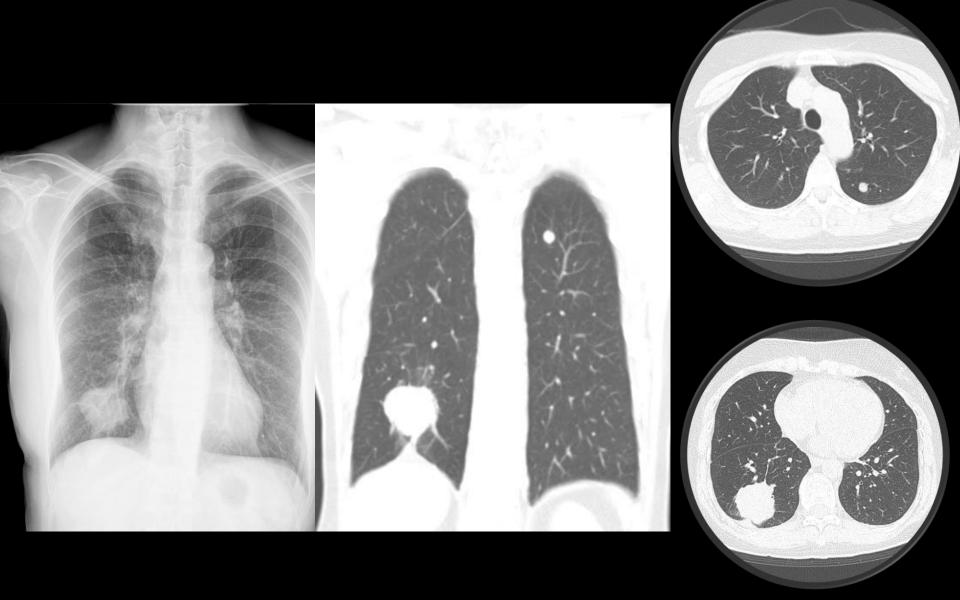

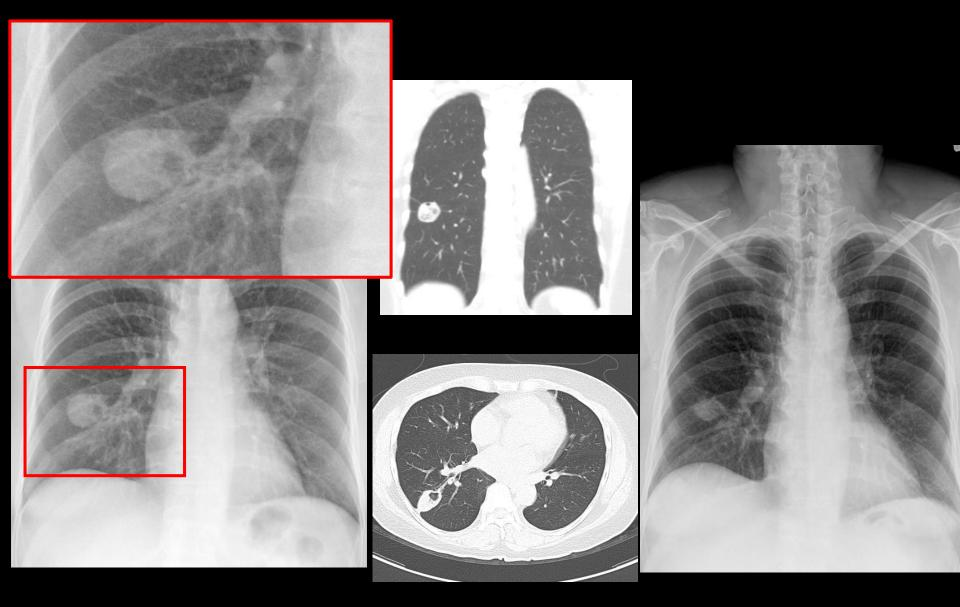

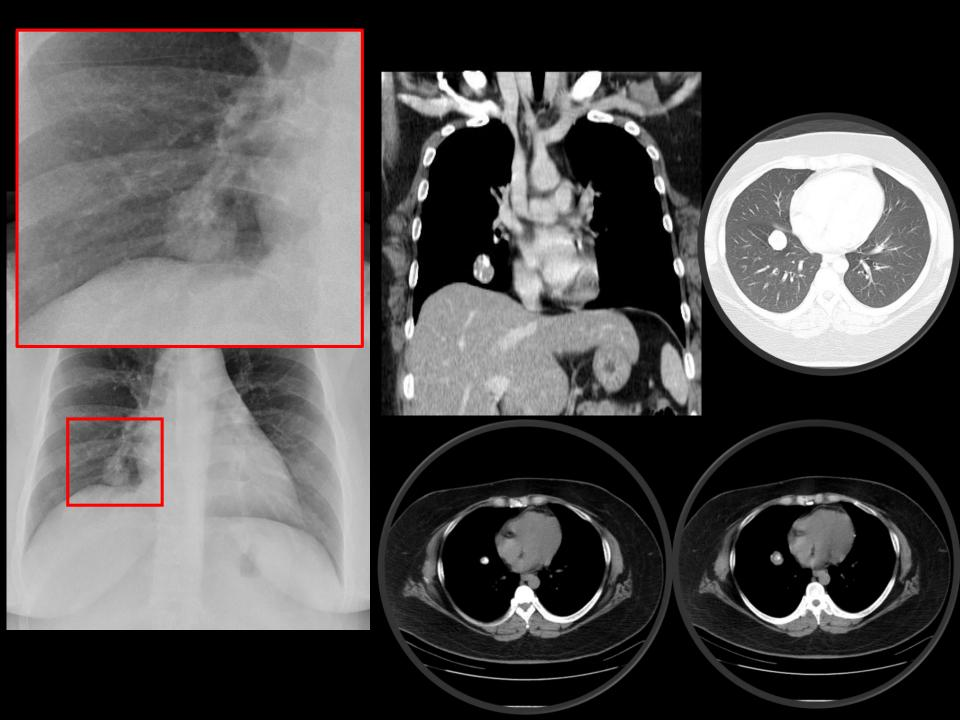



- ▼ Basic information
- ✓ Location
- Shape and Margin
- Density and calcification
- ✓ Cavitation
- ▼ Doubling time

- Accompanying signs
 - Relationship to hilum
 - Satellite lesions
 - Pleural or pericardial effusion
 - Lesions of other thoracic organs

Calcification

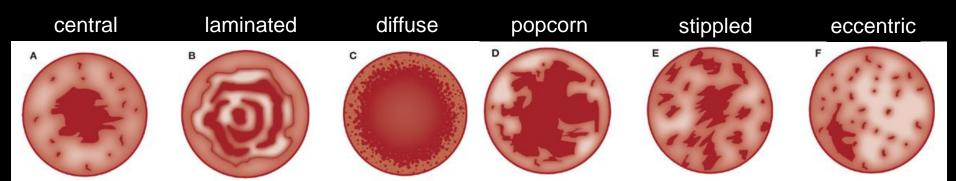

Figure 110-2 Patterns of calcification in nodules. **A.** Central. **B.** Laminated. **C.** Diffuse. **D.** Popcorn. **E.** Stippled. **F.** Eccentric. Patterns A, B, C, and D generally indicate a benign process; E and F suggest malignancy. (Data from Lillington GA. Management of solitary pulmonary nodules. Dis Mon. 1991;37(5):271–318.)

Benign calcification

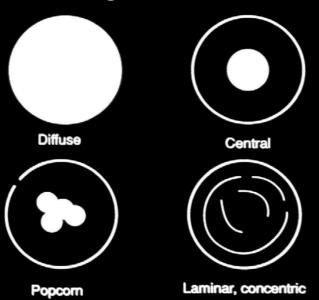



Approach to the Patient with Pulmonary Nodules | Thoracic Key Sebastian Lange Radiology of Chest Diseases

Calcification

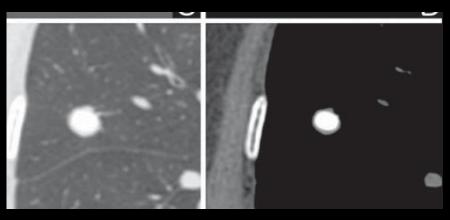

Diffuse

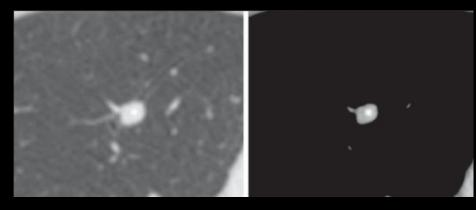

Central

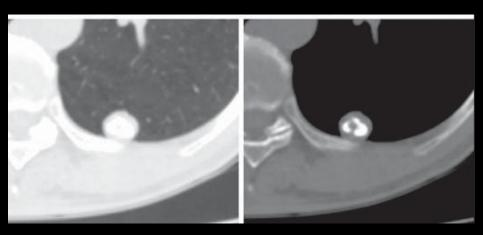

Popcorn

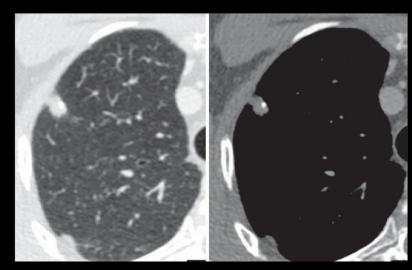

Ecentric

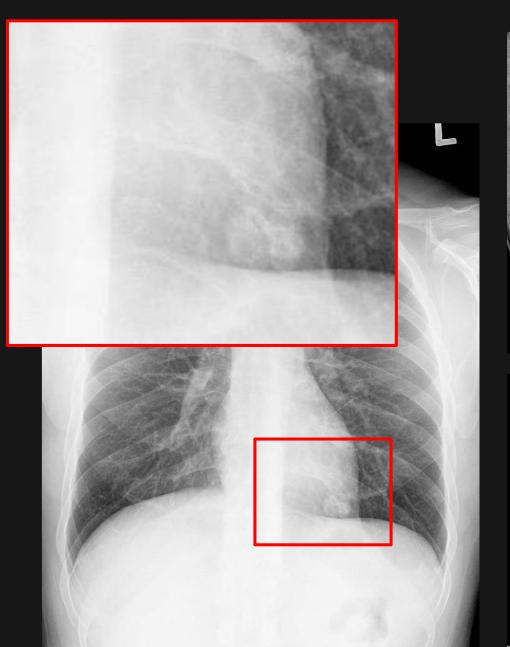

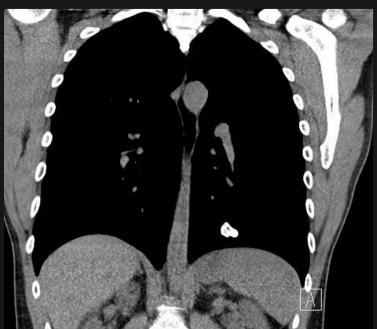

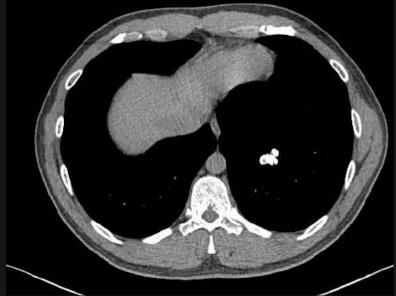

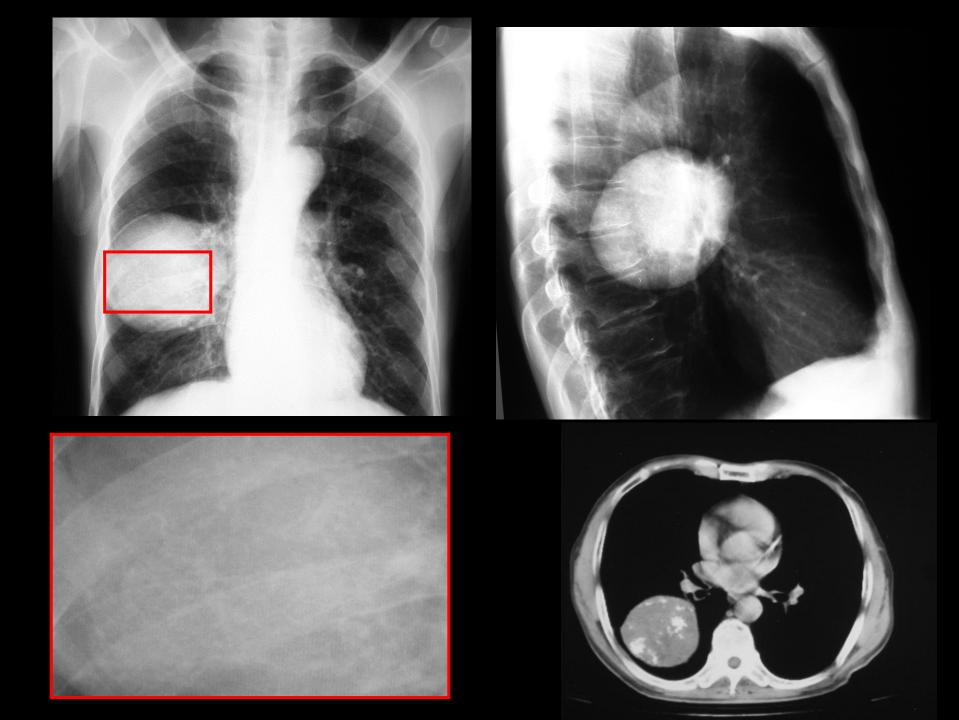



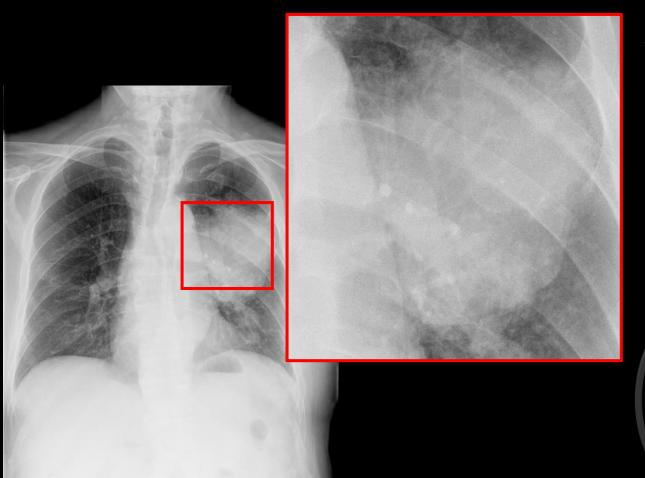

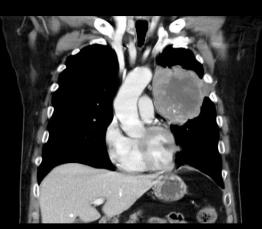

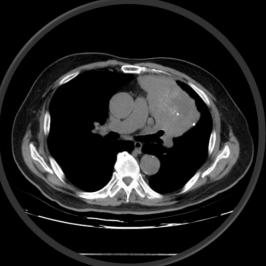

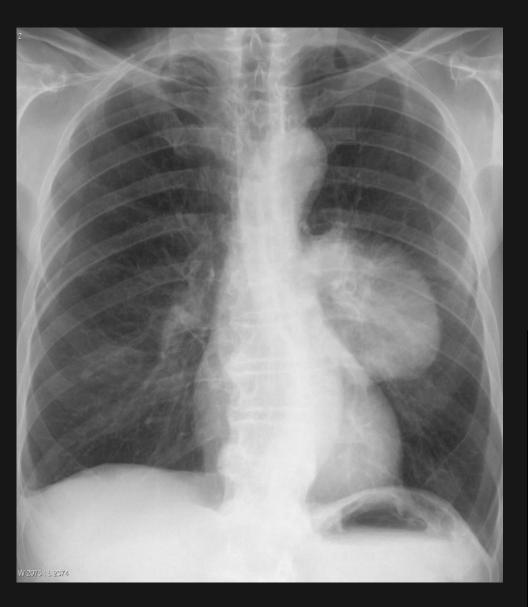

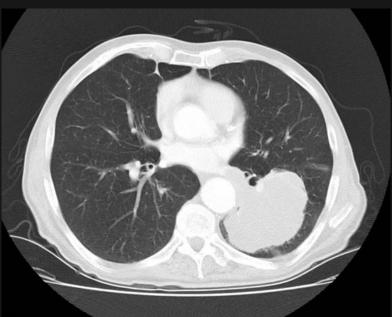

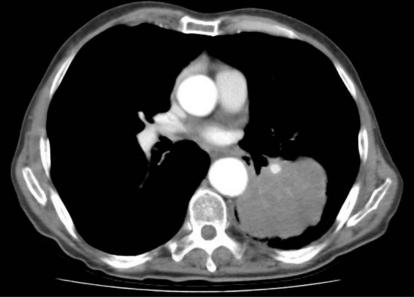

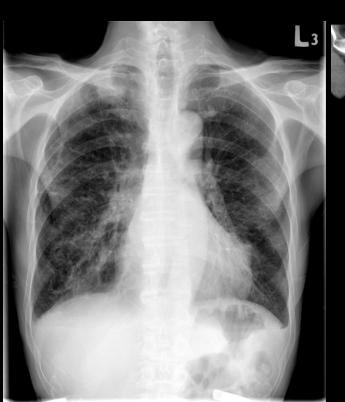

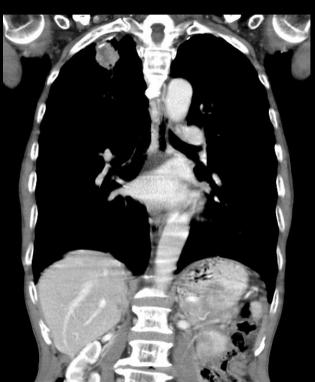

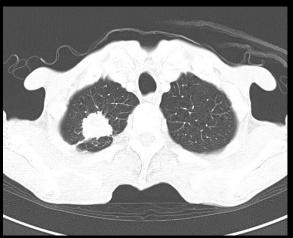

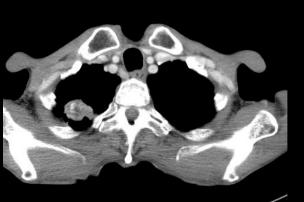



- ▼ Basic information
- ✓ Location
- Shape and Margin
- Density and calcification
- Cavitation
- ▼ Doubling time

- Accompanying signs
 - Relationship to hilum
 - Satellite lesions
 - Pleural or pericardial effusion
 - Lesions of other thoracic organs



Interpretation of cavitary lesions

- Cavitary wall
- Character of inner lining
- ∨ Nature of contents
- Multiplicity of lesions

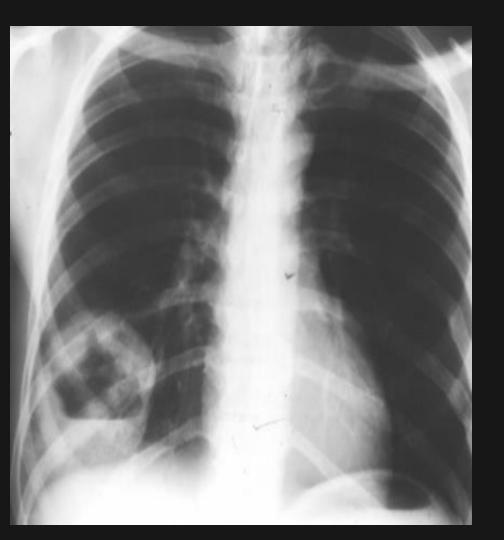

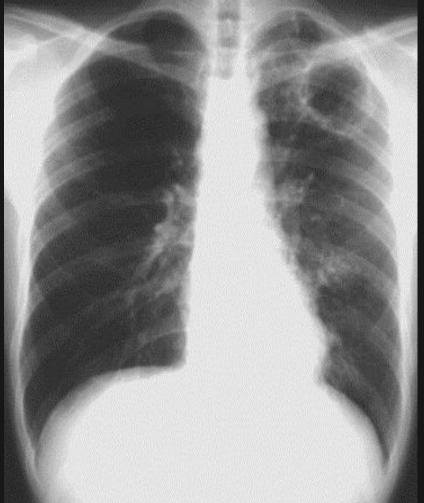

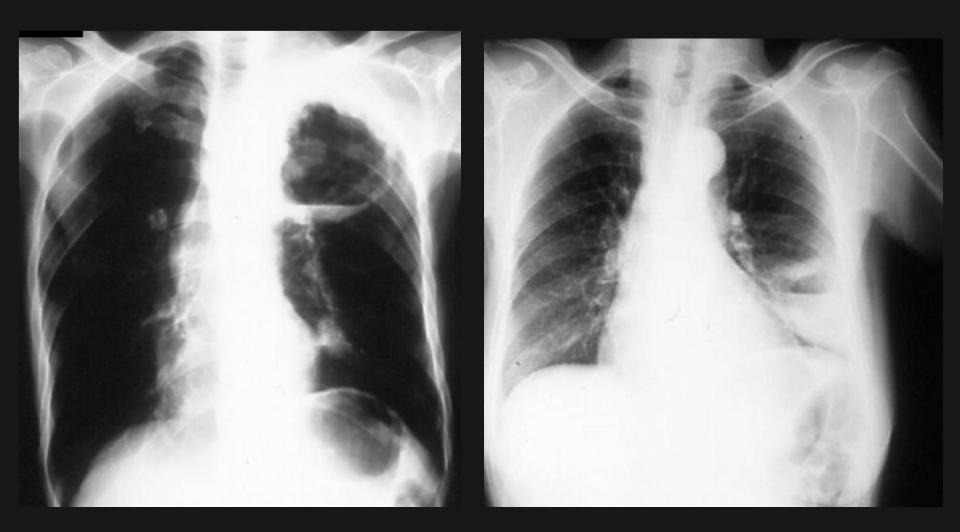

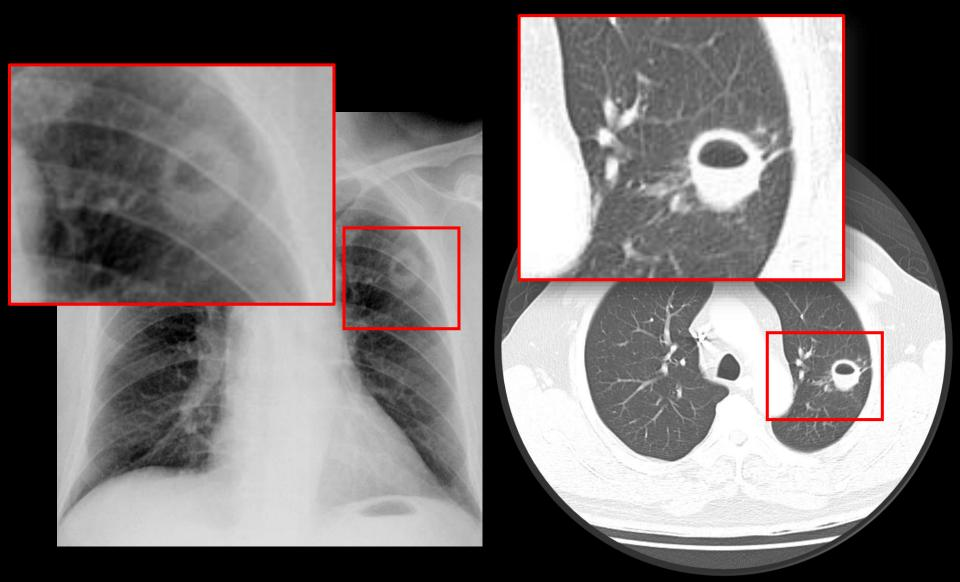

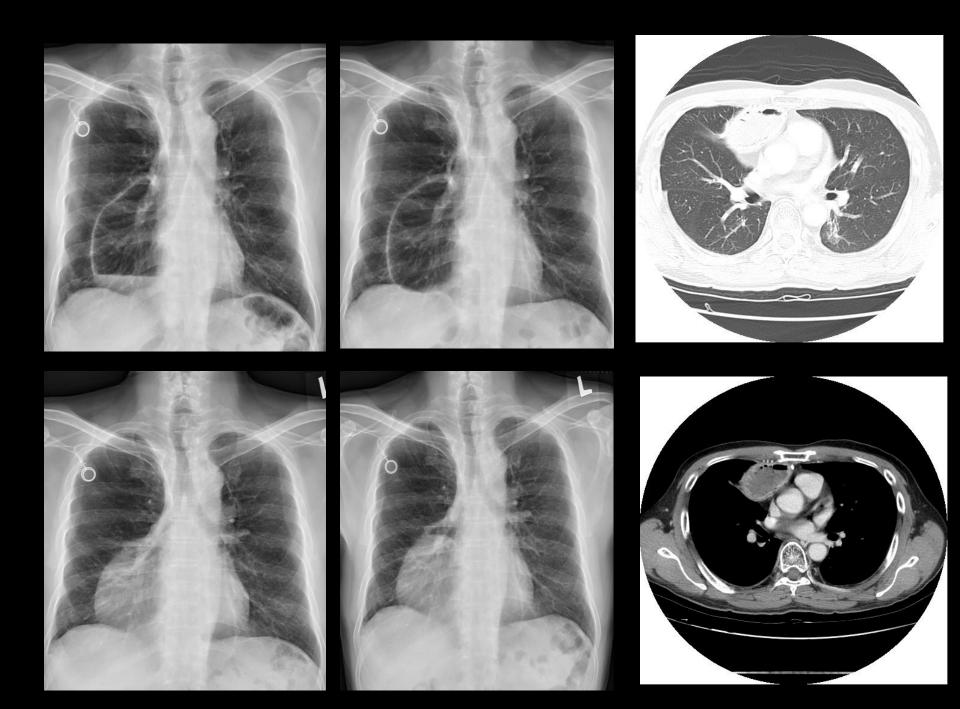



Interpretation of solitary pulmonary nodule and mass

- ▼ Basic information
- ✓ Location
- Shape and Margin
- Density and calcification
- ✓ Cavitation
- ▼ Doubling time

- Accompanying signs
 - Relationship to hilum
 - Satellite lesions
 - Pleural or pericardial effusion
 - Lesions of other thoracic organs

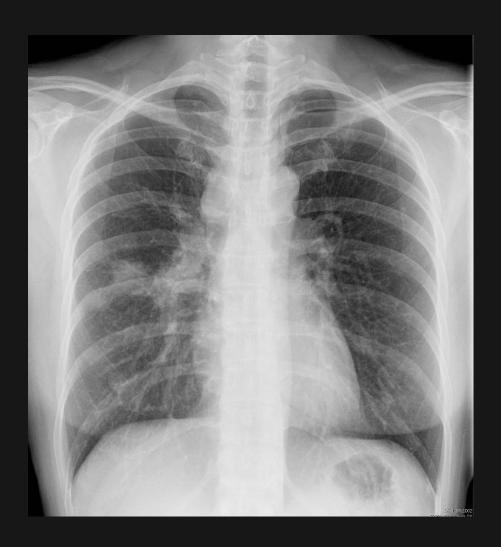

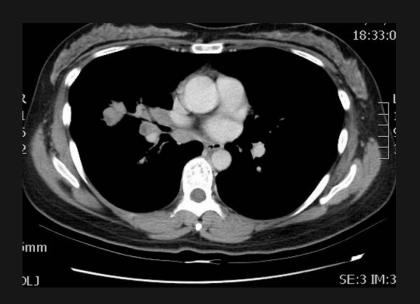

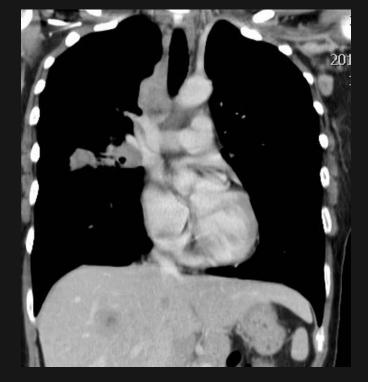

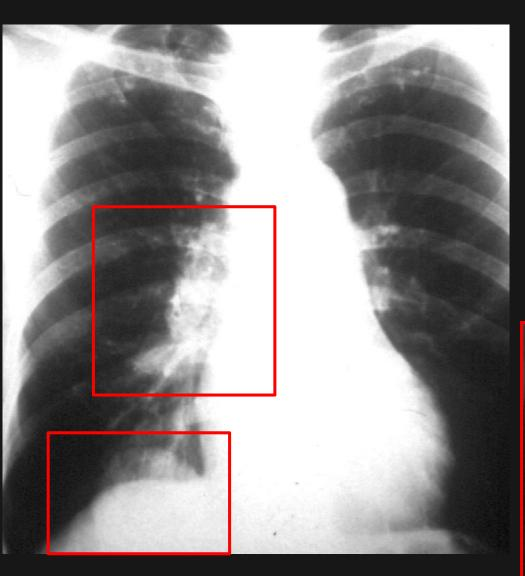

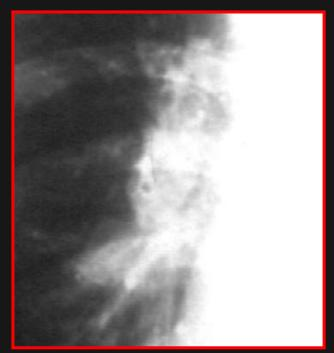

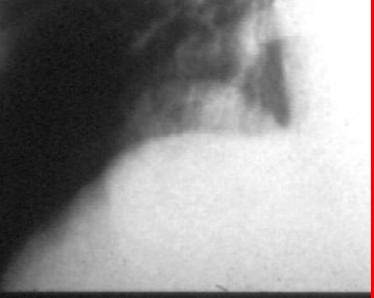

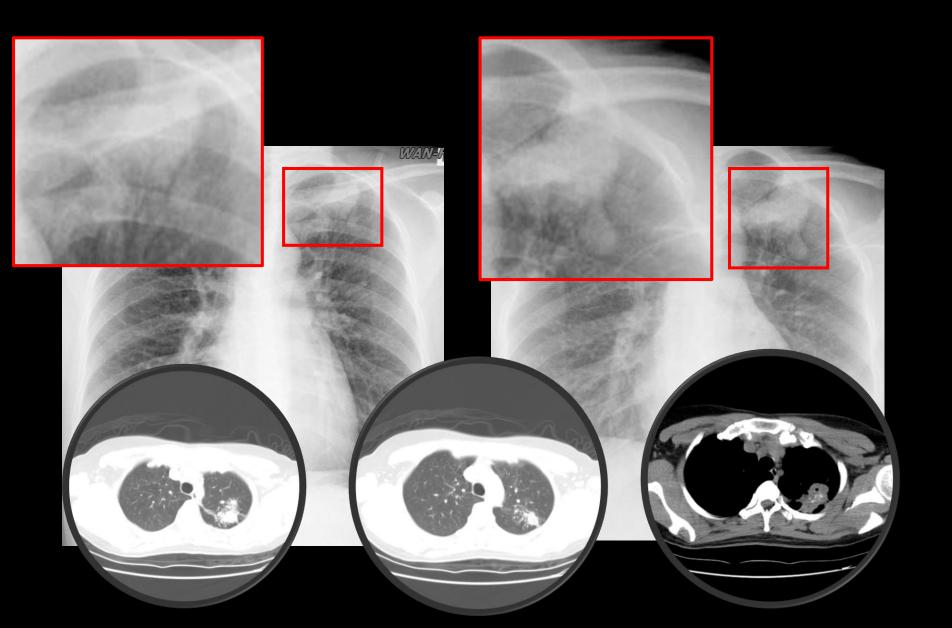

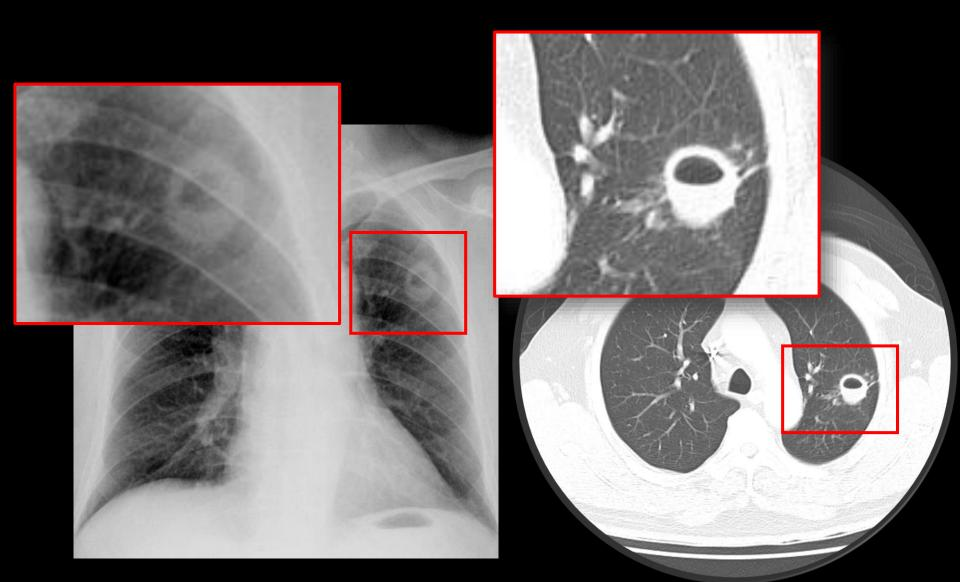

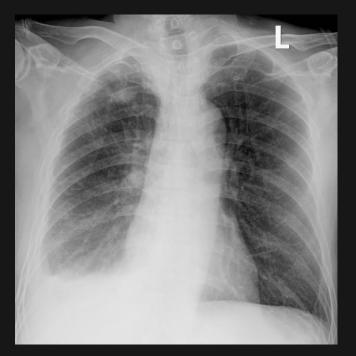

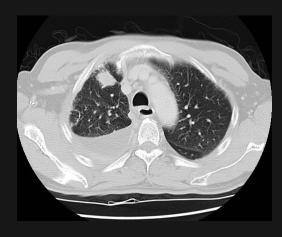

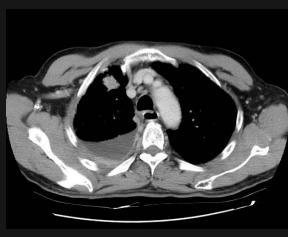

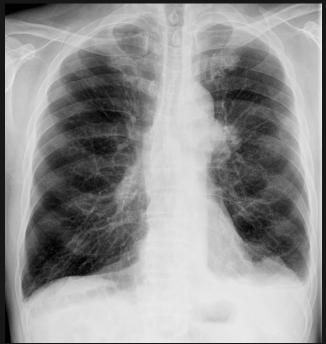

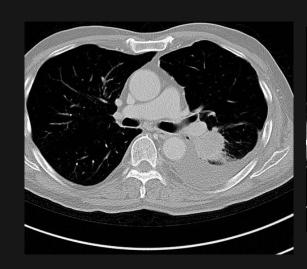

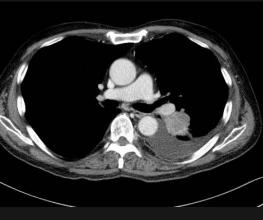

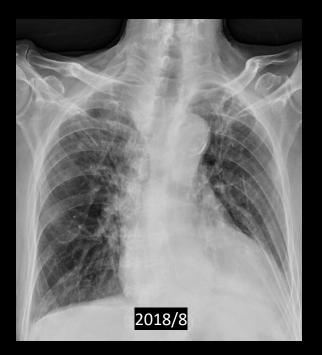

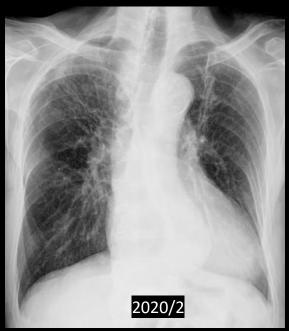

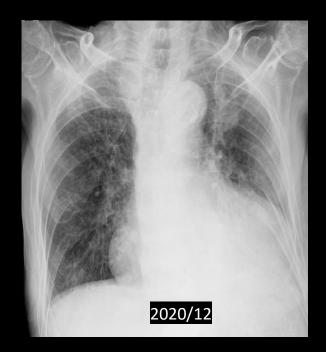

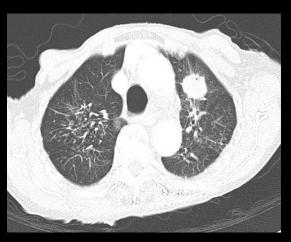

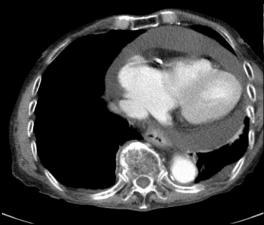

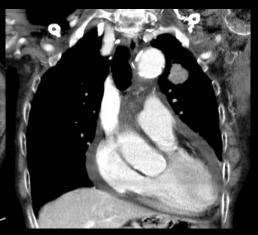

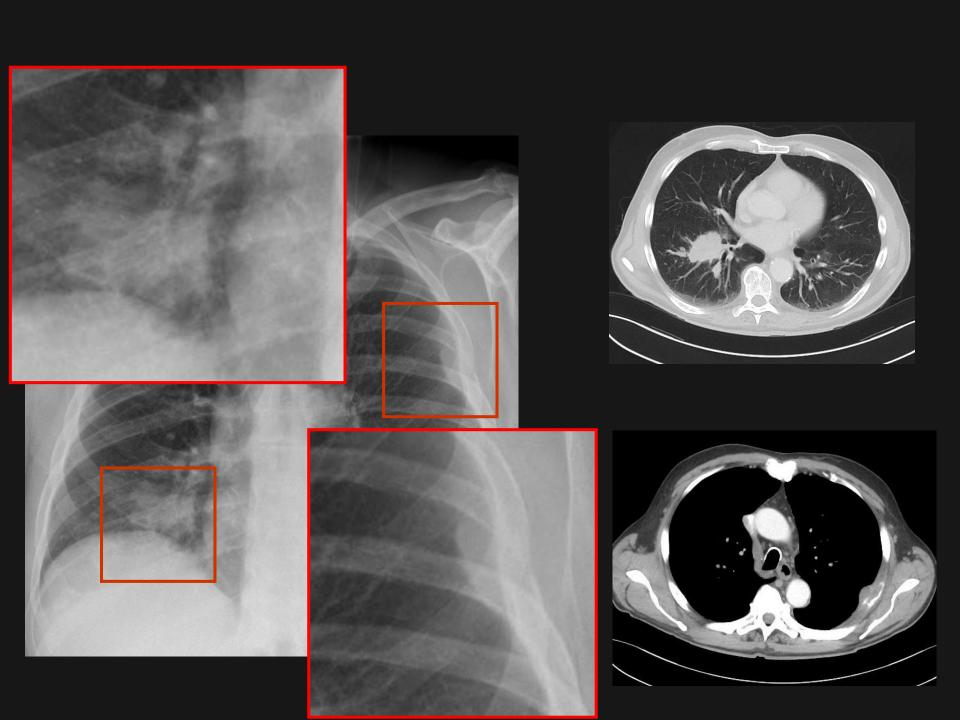

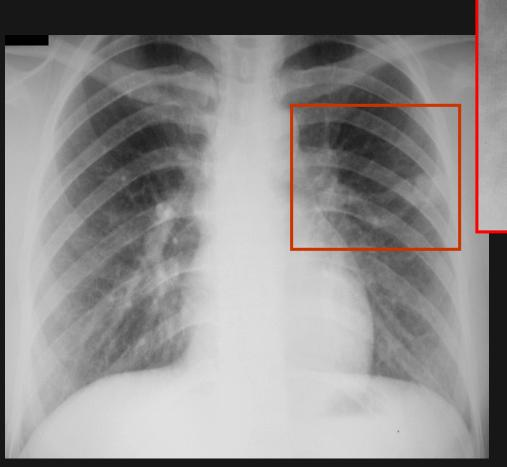

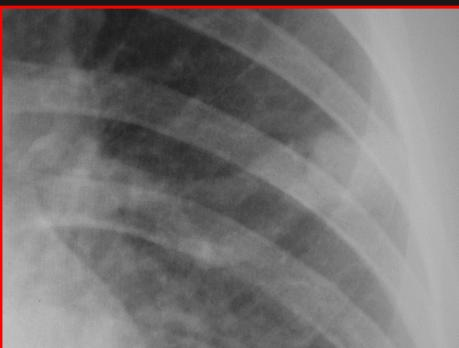

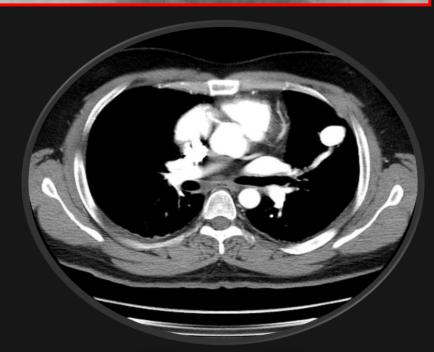



Interpretation of solitary pulmonary nodule and mass

- ▼ Basic information
- ✓ Location
- Shape and Margin
- Density and calcification
- ▼ Cavitation
- Doubling time

- Accompanying signs
 - Relationship to hilum
 - Satellite lesions
 - Pleural or pericardial effusion
 - Lesions of other thoracic organs

Average Radiographic Doubling Times

✓ Adenocarcinoma: 183 days

▼ Squamous & Large cell carcinoma: 100 days

Small Cell carcinoma: 33 days

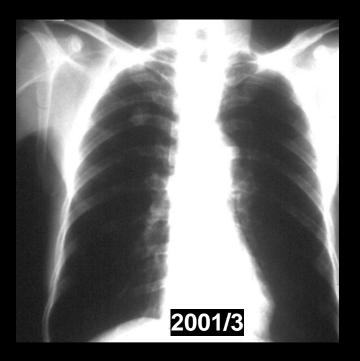

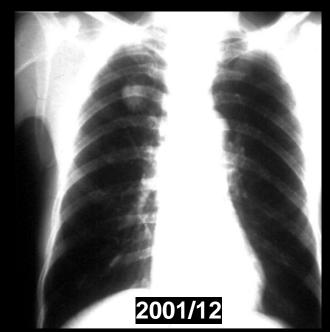

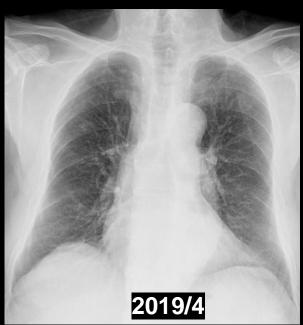

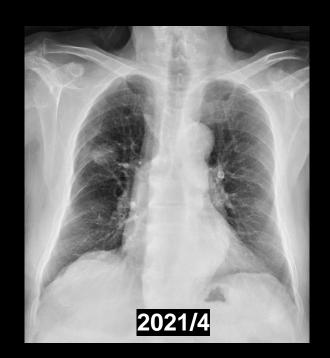

Multiple pulmonary nodules

- ∨ Neoplastic:
 - Metastasis
 - Primary
- Inflammatory (infectious and noninfectious):
 - Septic emboli
 - Granulomas
 - Fungal infection, viral infection
 - Rheumatoid nodule, Wegener's granulomatosis,
 - Sarcoidosis,
 - Langerhans' cell histiocytosis
- ✓ Others:
 - Silicosis
 - Hematoma

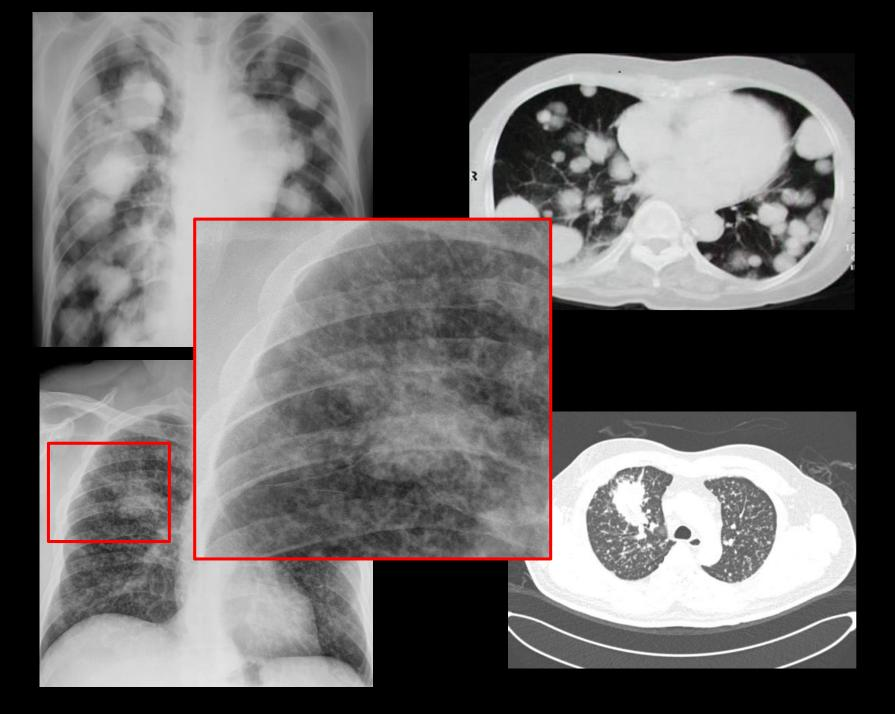

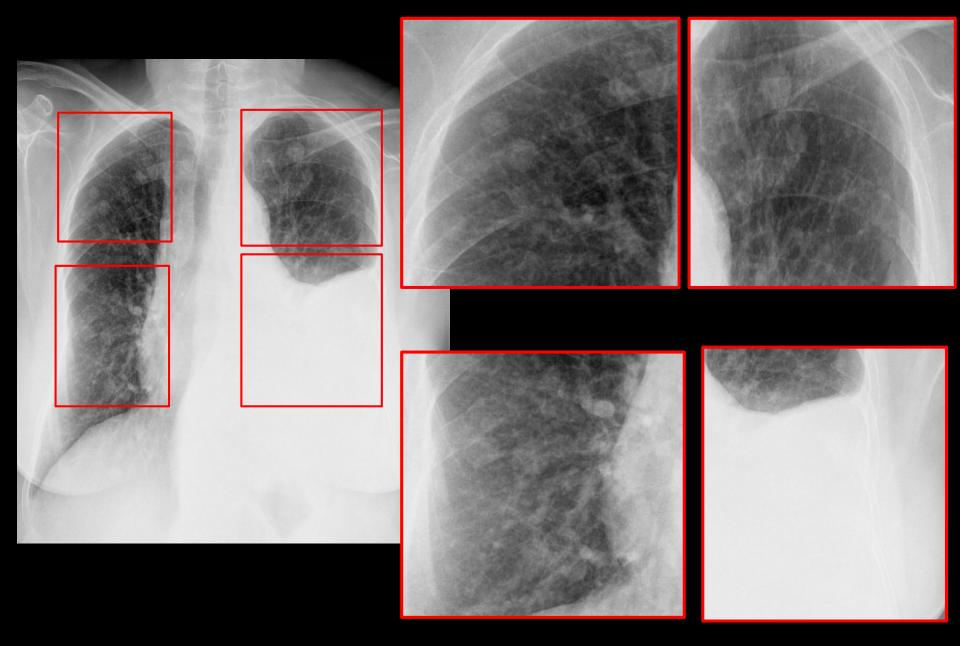

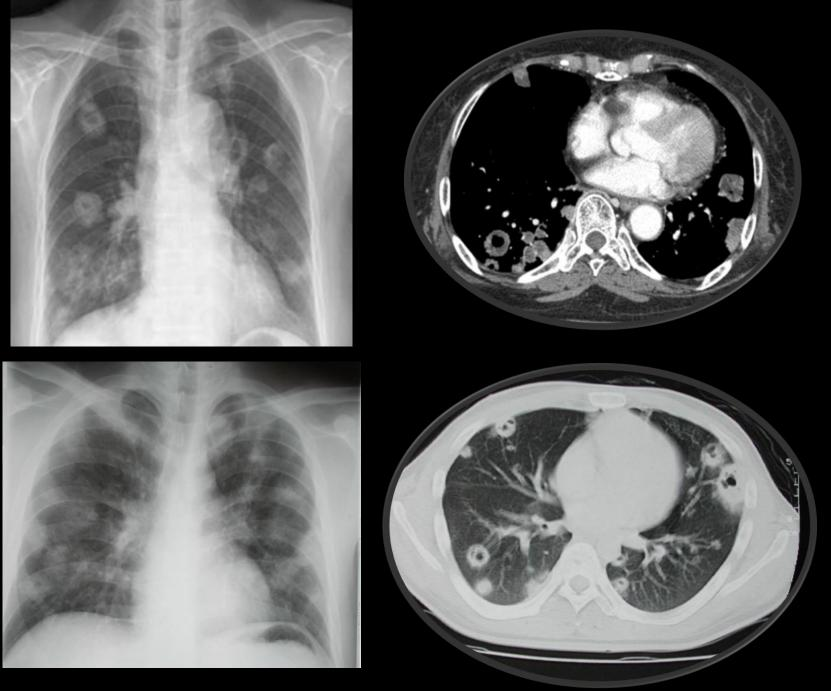

Tuberc Respir Dis 2012;72:448-451

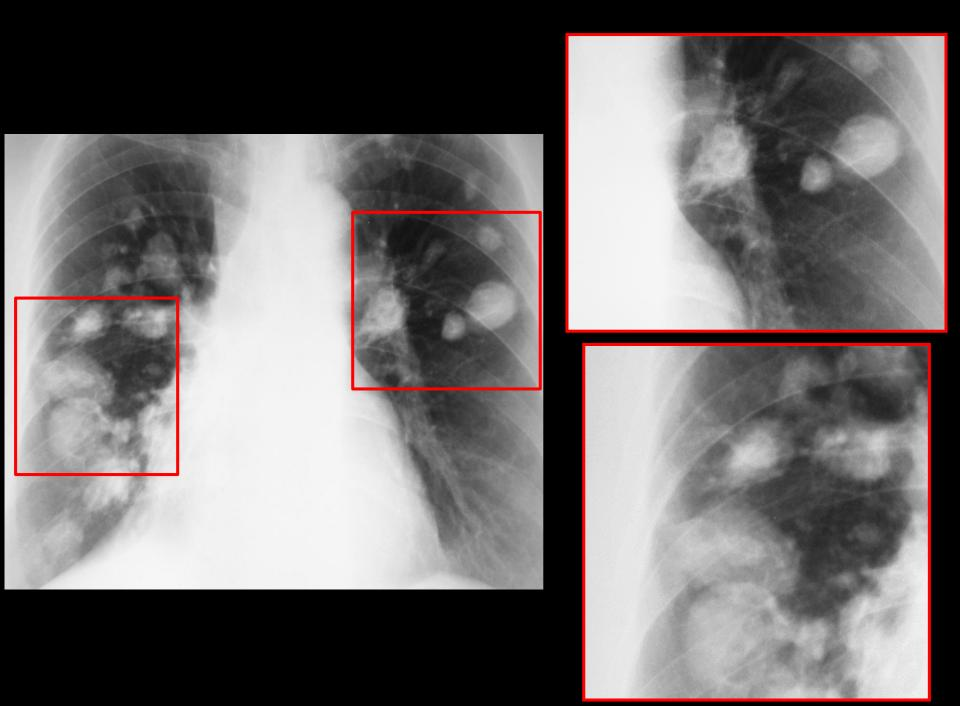

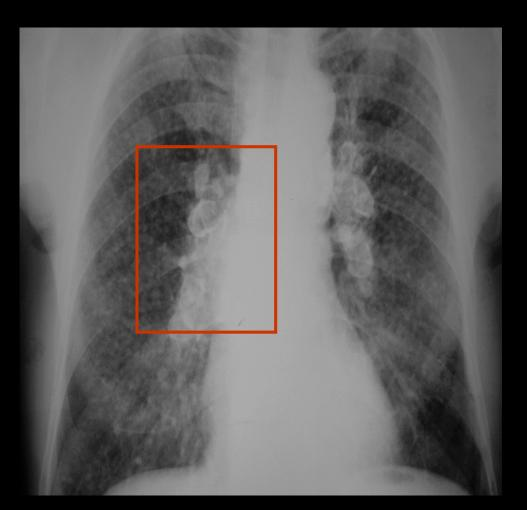

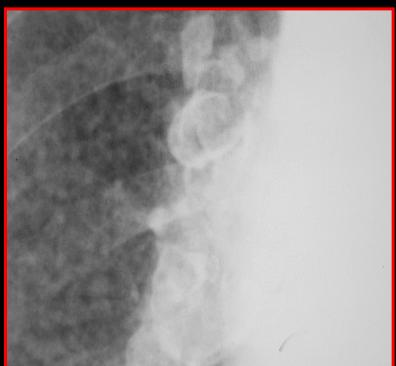

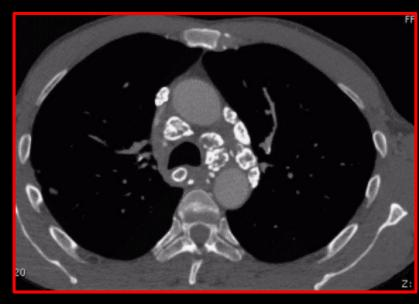

Various causes of round opacities in the P-A radiograph

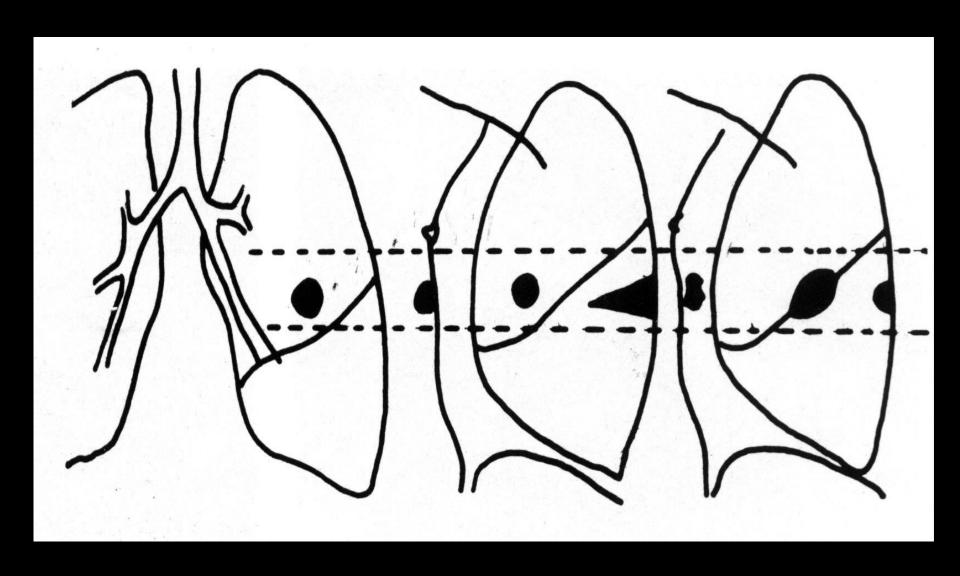

Tumor and nipple marker

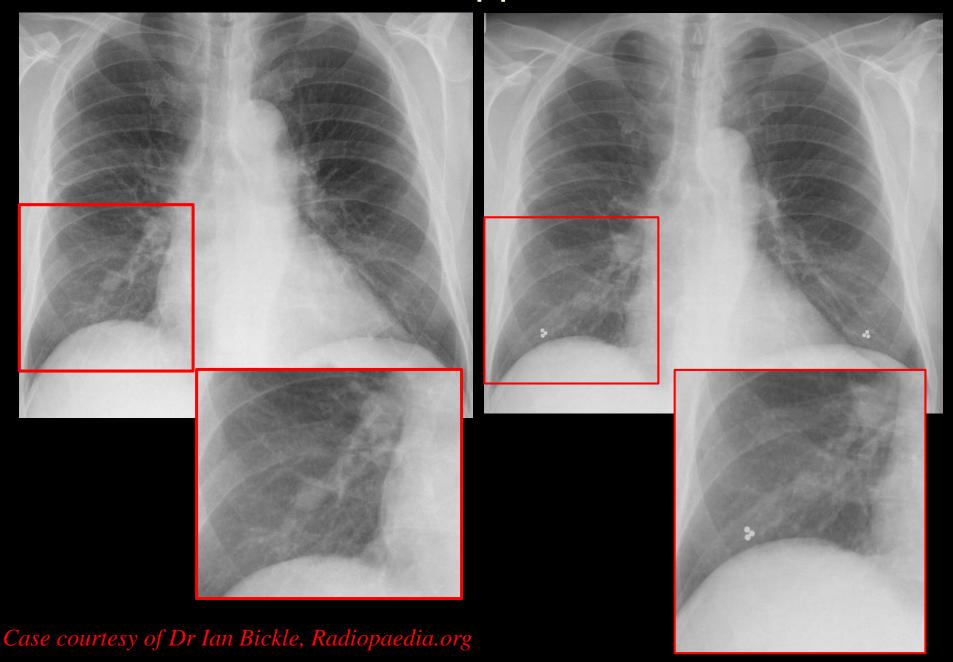

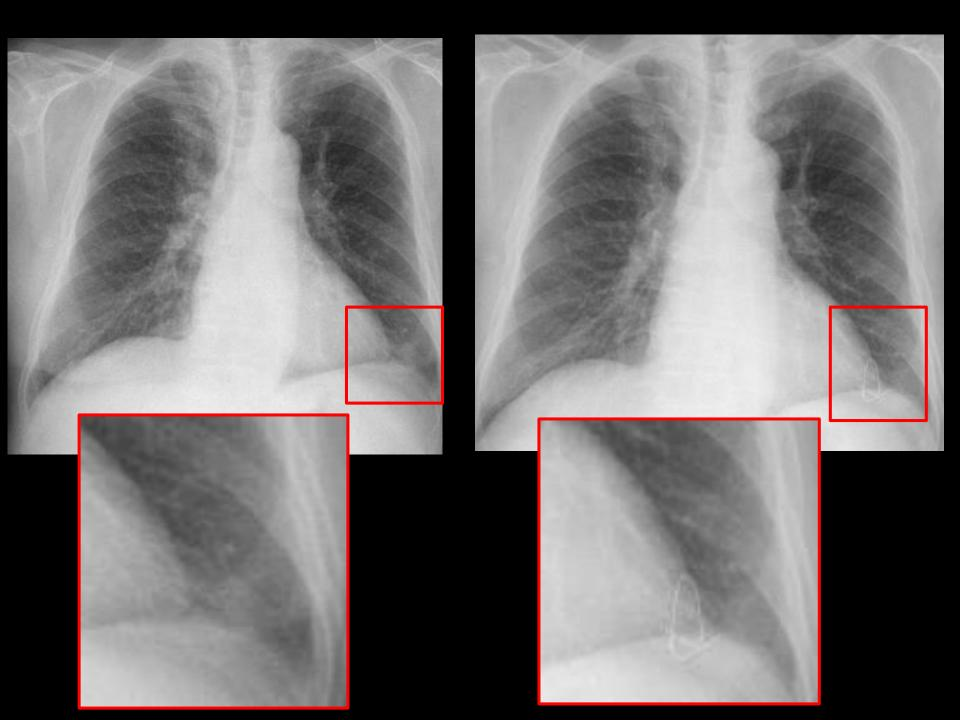

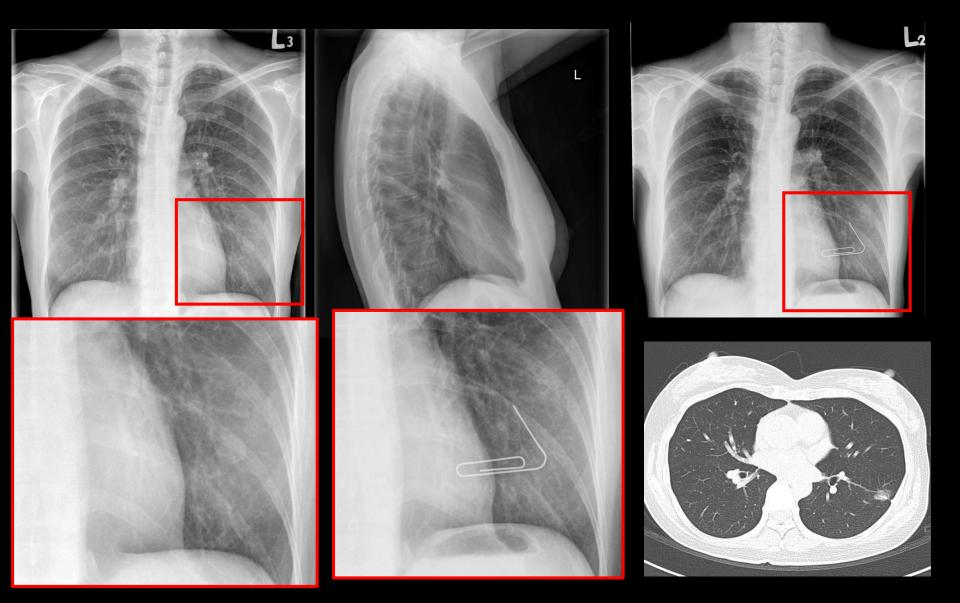

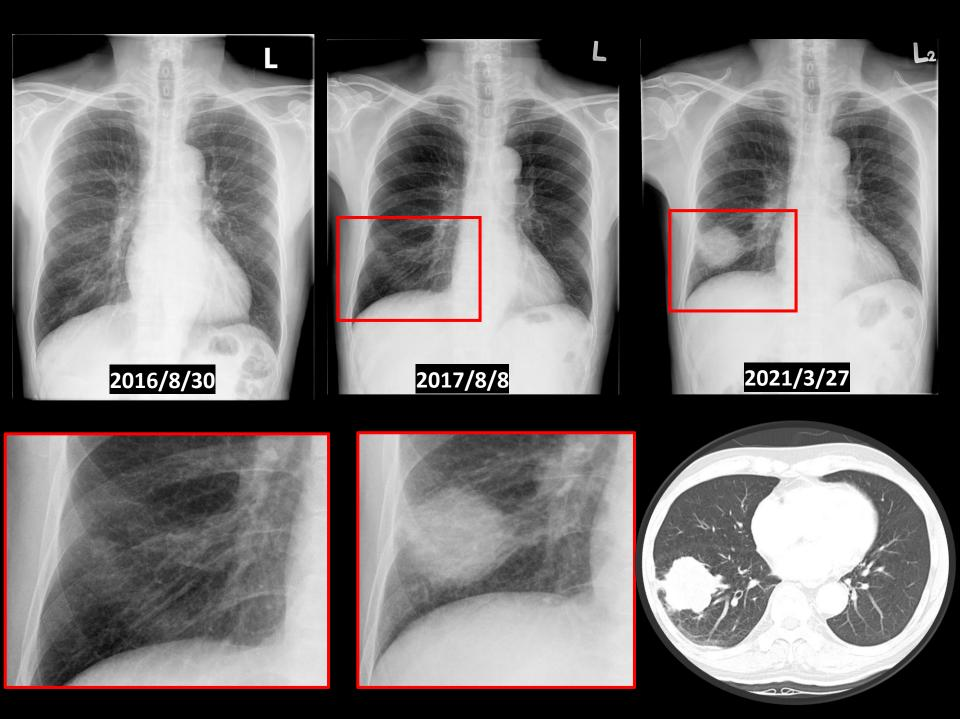

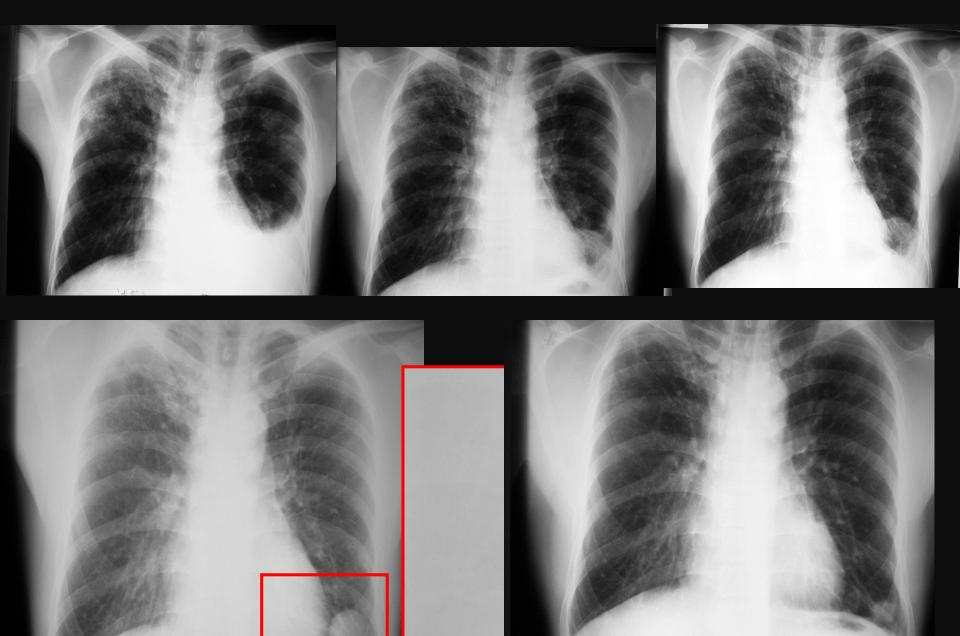

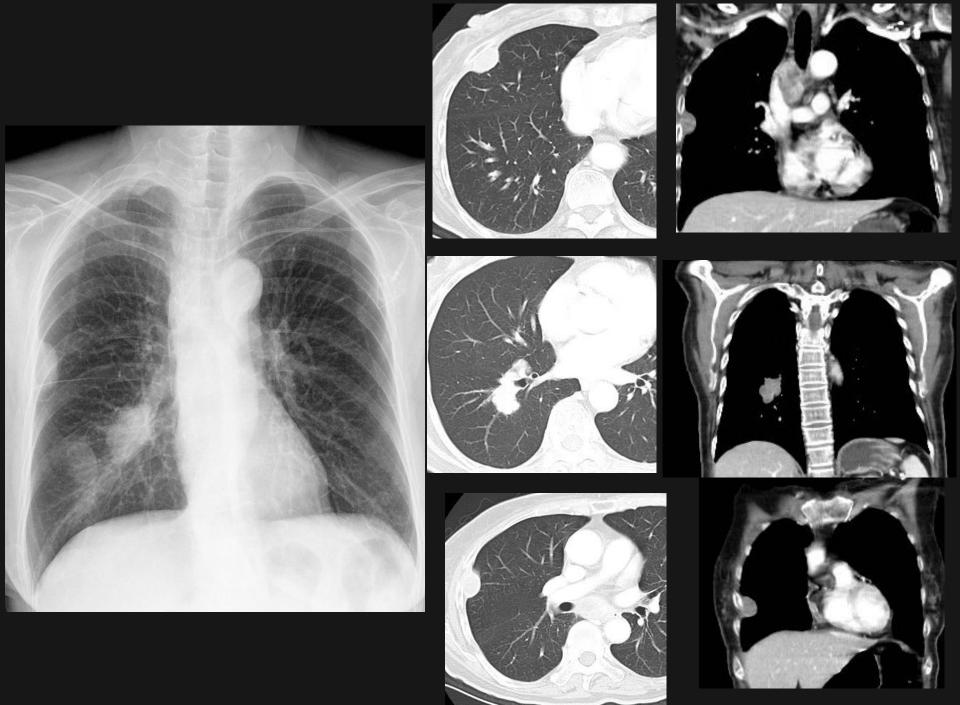

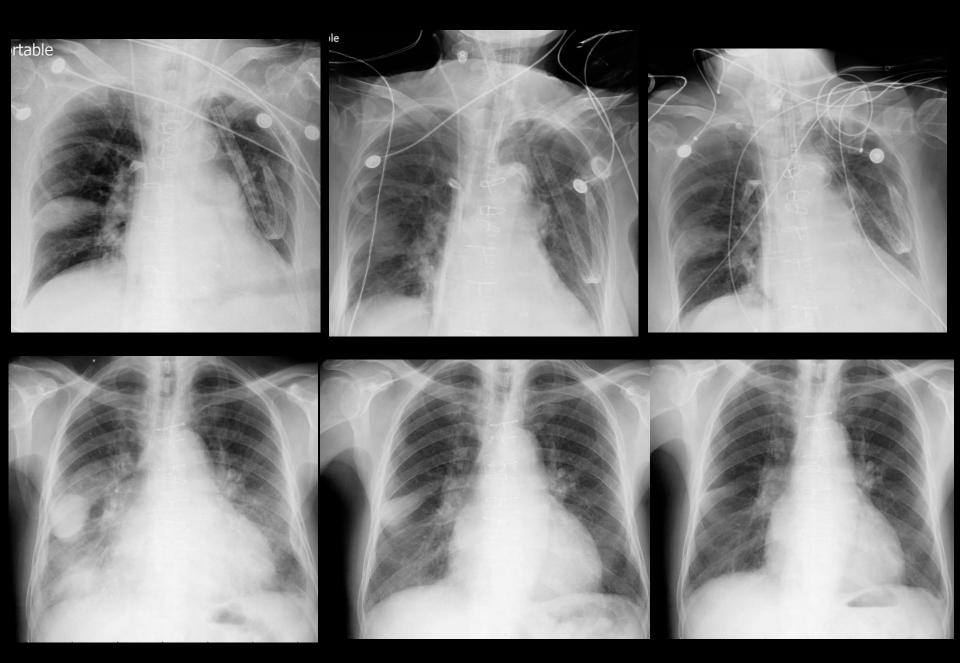

Turkish Journal of Emergency Medicine 17 (2017) 121-12:

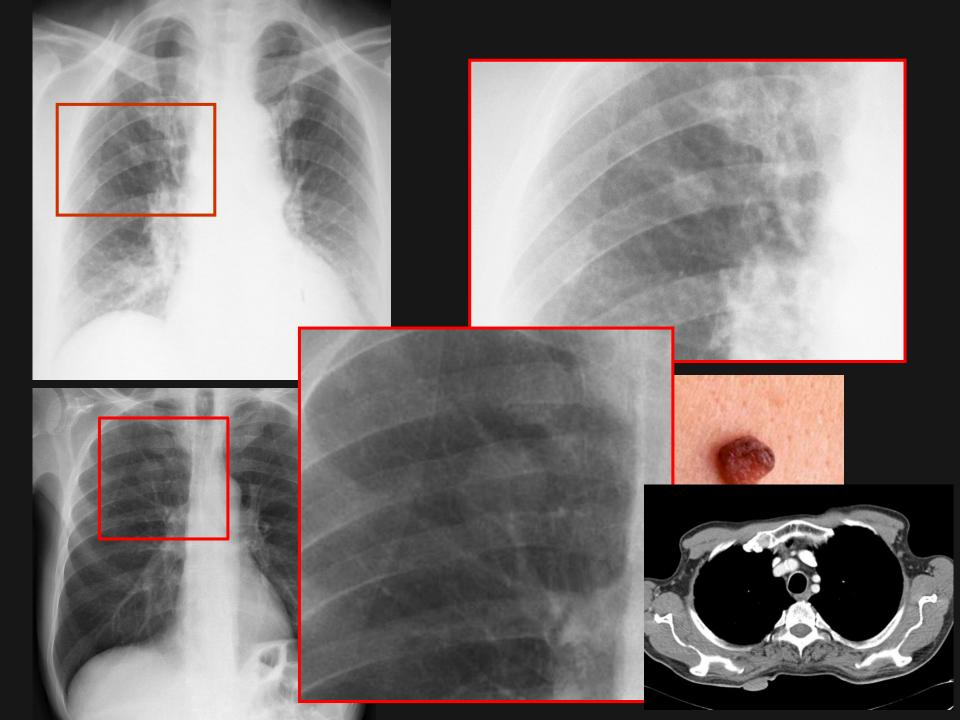

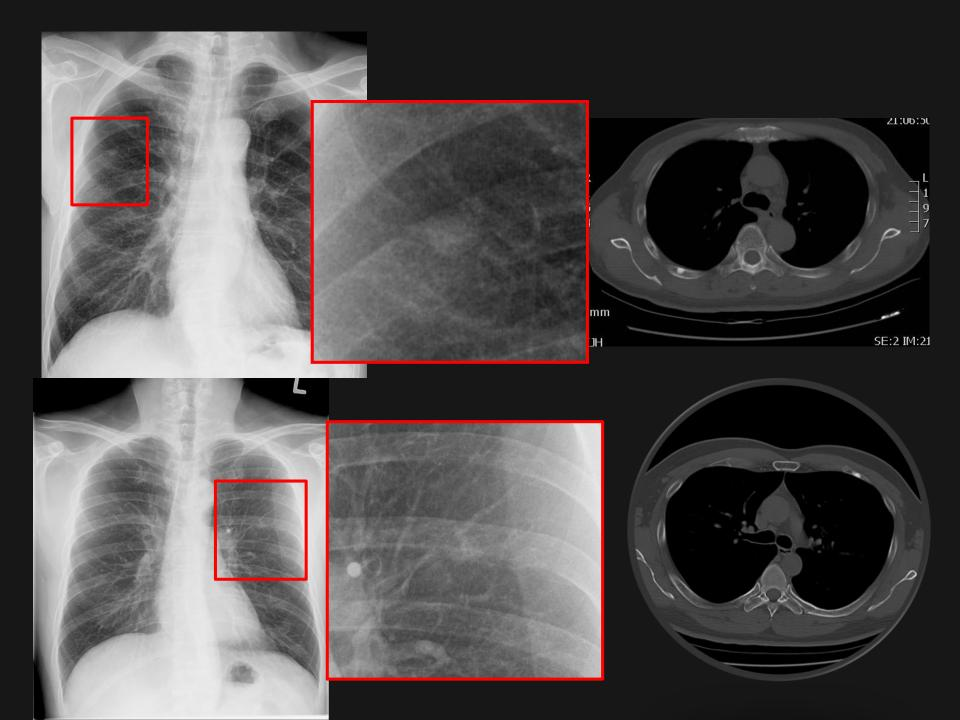

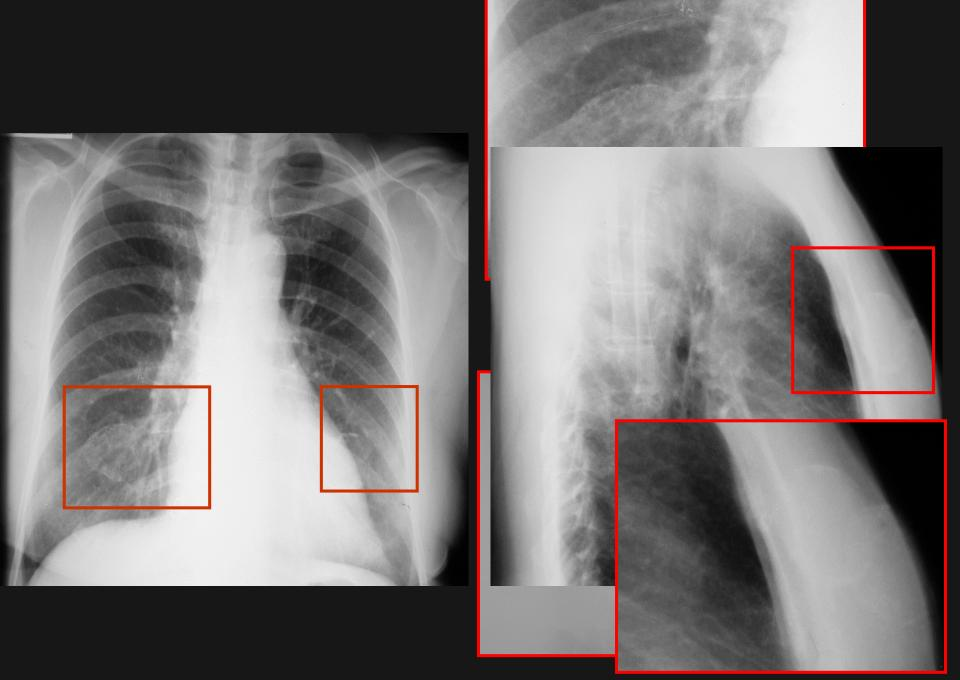

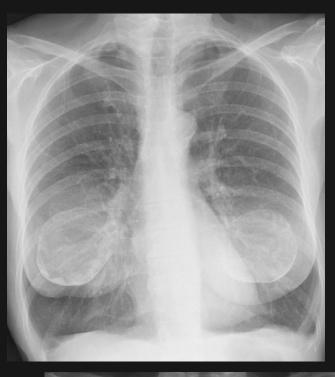

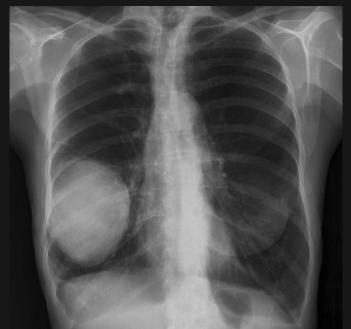

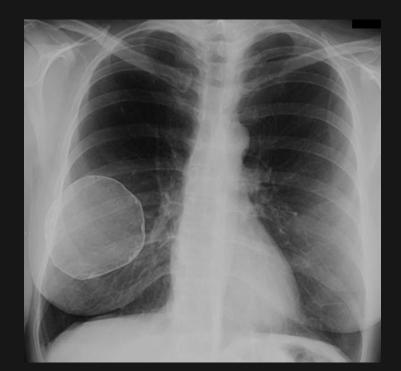

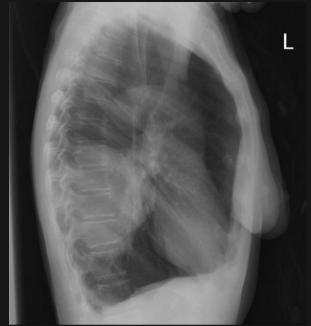

Thank you for your attention

