111年胸腔暨重症專科醫師考試_影像學

題目		答案 答	影像
1.	69 y/o man had chronic cough for several years.	Pneumoconiosis	R OBA
2.	65-year-old man	Left flail chest with hemothorax	R AP recumbency
3.	42-year-old woman, no symptoms	Left 2nd rib chondrosarcoma	05J
4.	A 60 y/o male had suffered from shortness of breath and hoarseness for 2 weeks; dysphagia and BW loss for 3	Esophageal cancer with trachea invasion s/p trachea stent	

	months.		
5.	This 59-year-old	Bronchiectasis/	
	man had	chronic obstructive	
	progressive	pulmonary disease	
	duspnea, initially		00
	on exertion then		
	even at resting if		
	without O2		
	supplement, for		
	years. The		
	condition		
	progressed and		and the same of
	he had been		
	depended on O2		
	supplement at		A CONTRACTOR OF THE PARTY OF TH
	home.		
6.	60 y/o man had	Malposition of ET tube	R87
	shock admitted to	and NG tube	
	ICU.		
			1000
			Del.
7.	Health exam. No	Azygous fissure	R26
	any clinical		VA DO
	symptoms.		
			34
		<u> </u>	

8.	44-year-old man,Past smoker,2ppd for two years Progressive exertional dyspnea in recent 3 months.	Trachea adenoid cystic carcinoma	R
9.	A 58 y/o woman had dry eye and discomfort for a long times. Panuveitis was impressed.	Sarcoidosis	4.98
10.	A 63-year-old man had chonic cough & progressive exertional dyspnea during recent 12 months.	pneumoconiosis	PA

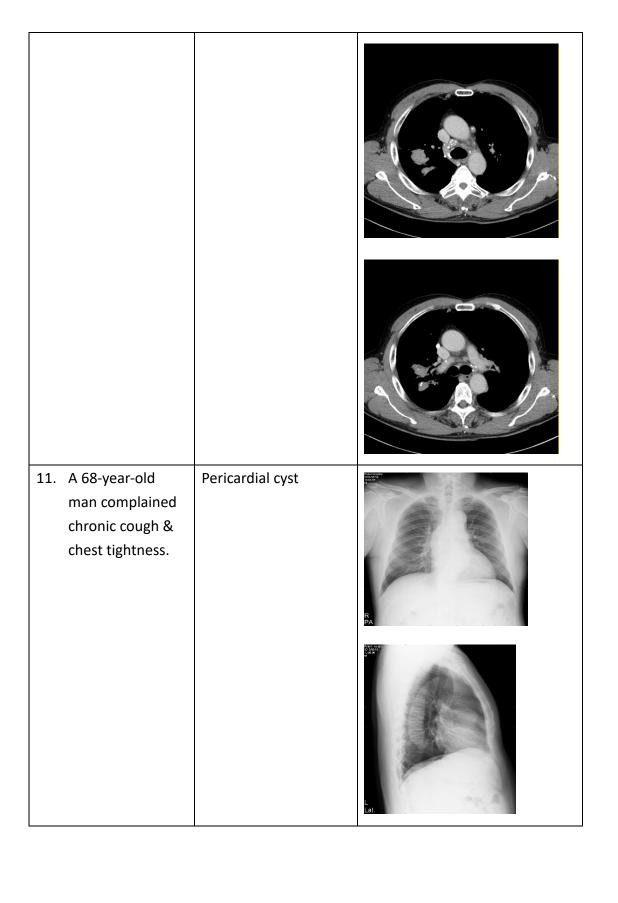

12.	A 71-year-old man had history of dysphagia. No fever, SOB or chest pain.	Esophageal cancer post colon interposition	
13.	A 68-year-old man had dry cough & progressive exertional dyspnea during recent 6 months.	interstitial pneumonitis (idiopathic pulmonary fibrosis)	n 12
14.	46 y/o male, general malaise, poor appetite for 2-3 weeks.	Germ cell tumor	LO4

			LO4
15.	62 y/o male, fever and dyspnea for 1 week Underlying tongue ca.	Left pneumothgorax Right lung abscess Endotracheal tube too shallow R jugular CVP in situ	
16.	76 y/o male, hemoptysis, BW loss.	RUL lung ca, endobronchial obstruction and first rib destruction	
17.	80 y/o female, productive cough for 1 month.	Military TB	And the second s

18.	49 y/o male, no symptoms.	Esophageal ca s/p gastric tube reconstruction	
19.	62 y/o female, shortness of breath, 呼吸有 異音.	Tracheal stenosis, post TB infection	CO C
20.	32 y/o female, shortness of breath.	Pulmonary alveolar proteinosis	PKC

21. 52 y/o male, dysphagia.	Esophageal cancer	RMO
22. 64 y /o male, chest pain.	Hiatal hernia and achalasia	RWH
23.	1.One lung intubation with LLL collapse 2. s/p pacemaker implantation	R

24.		Ganglioneuroma (posterior mediastinal mass)	R STANDING
25.	44 y/o man had CXR on health examination.	Right side aorta	R
26.	A 86-year-old man complained of weakness, no chest discomfort.	Prostate cancer with diffuse bony osteoblastic metastases.	PIS CONTRACTOR OF THE

27. A 63-year-old man complained of cough for months.

Lung cancer, RLL, Lt 3rd rib metastasis

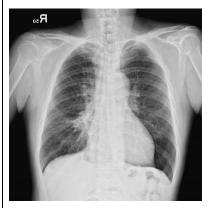

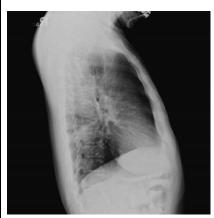

28. A 84-year-old man complained of dyspnea for weeks.

Interlobar pleural
effusion (lentiform
mass-like lesion in Rt
major fissure), Rt side
pleural effusion,
(+Congestive heart
failure),
Other names:
Phantom tumour,
Pseudotumour,
(incomplete border
sign on PA)

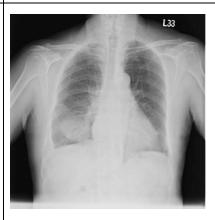

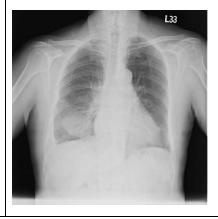

29. A 55-year-old Coarctation of aorta (figure of 3 sign on PA man was & Lat), others: admitted to a CV cardiomegaly, s/p ward. A CM specialist was pacemaker consulted for abnormal CXR finding. 30. 56 y/o male 請問 Pulmonary CT的診斷為何? sequestration, LLL













